

Citation: Huang H, Liu Y, Wang L, Li W (2017) Age-related macular degeneration phenotypes are associated with increased tumor necrosis-alpha and subretinal immune cells in aged Cxcr5 knockout mice. PLoS ONE 12(3): e0173716. doi:10.1371/journal.pone.0173716

Editor: Michael E. Boulton, Indiana University School of Medicine, UNITED STATES

Received: September 6, 2016

Accepted: February 24, 2017

Published: March 10, 2017

Copyright: © 2017 Huang et al. This is an open access article distributed under the terms of the Creative Commons Attribution License, which permits unrestricted use, distribution, and reproduction in any medium, provided the original author and source are credited.

Data Availability Statement: All relevant data are within the paper.

Funding: This work is supported by Brightfocus Foundation (118211; H.H.), Wilmer Pooled Professor Funds (H.H.), and an unrestricted gift from RBP (Wilmer). The funders had no role in study design, data collection and analysis, decision to publish, or preparation of the manuscript.

Competing interests: The authors have declared that no competing interests exist.

RESEARCH ARTICLE

Age-related macular degeneration phenotypes are associated with increased tumor necrosis-alpha and subretinal immune cells in aged Cxcr5 knockout mice

Hu Huang¹*, Ying Liu^{1,2}, Lei Wang¹, Wen Li^{1,3}

1 The Wilmer Eye Institute, Johns Hopkins University School of Medicine, Baltimore, MD, United States of America, 2 Aier Eye Hospital of Changsha, Hunan, China, 3 School of Ophthalmology, Central South University, Changsha, Hunan, China

* hhuang27@jhmi.edu

Abstract

The role of chemokine receptor in age-related macular degeneration (AMD) remains elusive. The objective of this study is to investigate the role of chemokine receptor Cxcr5 in the pathogenesis of AMD. Cxcr5 gene expression levels (mRNA and protein) are higher in the retina and retinal pigment epithelium (RPE) of aged C57BL/6 wild type mice than younger ones. Vascular and glial cells express Cxcr5 and its ligand Cxcl13 in mouse retina. Aged Cxcr5 knockout (-/-) mice develop both early and late AMD-like pathological features. White and yellow spots, which look like drusen in humans, were identified with fundscopic examination. Drusen-like sub-RPE deposits with dome-shaped morphology were characterized on the sections. RPE vacuolization, swelling, and sub-RPE basal deposits were illustrated with light and transmission electron microscope (TEM). TEM further illustrated degenerated and disorganized RPE basal infoldings, phagosomes and melanosomes inside RPE, as well as abnormal photoreceptor outer segments. Lipofuscin granules and lipid droplets in the subretinal space, RPE, and choroid were revealed with fluorescence microscope and oil-red-O staining. Increased IgG in RPE/choroid were determined with Western blots (WB). WB and immunofluorescence staining determined RPE zona occuldens (ZO)-1 protein reduction and abnormal subcellular localization. TUNEL staining, outer nuclear layer (ONL) measurement and electroretinogram (ERG) recording indicated that photoreceptors underwent apoptosis, degeneration, and functional impairment. Additionally, spontaneous neovascularization (NV)-like lesions develop in the subretinal space of aged Cxcr5^{-/-} mice. The underlying mechanisms are associated with increased subretinal F4/80⁺ immune cells, some of which contain RPE marker RPE65, and up-regulation of the multifunctional cytokine tumor necrosis factor-alpha (TNF-α) in RPE/choroid and retina. These findings suggest that Cxcr5 itself may be involved in the protection of RPE and retinal cells during aging and its loss may lead to AMD-like pathological changes in aged mice.

Introduction

Age-related macular degeneration (AMD) is the most common cause of vision loss in the people aged 65 and older in the western world. Dry (atrophic) and wet (neovascular) AMD are the two major types of AMD. Dry AMD is characterized by retinal pigment epithelium (RPE) death; the hallmarks of wet AMD are choroidal neovascularization (CNV) and retinal angiomatous proliferation (RAP) [1]. While anti-VEGF is a treatment for wet AMD [2, 3], no treatment option is available for dry AMD. To discover new treatments for AMD, it is necessary to understand its etiology and pathophysiology. Drusen, subretinal or sub-RPE deposits are the early clinical hallmarks of AMD [4]. RPE death, photoreceptor degeneration, and CNV formation (in severe cases) occur in the later stages [5]. Both environmental triggers and genetic predisposition contribute to the disease development. The known environmental factors include cigarette smoking, light history, aging, diet, and race [6]. The identified susceptible genes include CFH [7-9], ABCA4 [10], ApoE [11], SOD1 [12] and Cx3cr1 [13] (see reviews for more details [14–17]). The interactions of environmental risk factors and susceptible gene variants can create state of oxidative stress, inflammation, and/or hypoxia [17-19]. Chronically, these pathological conditions cause damage to the photoreceptor/RPE/Bruch's Membrane (BM)/ choriocapillaris complex, resulting in the initiation and progression of AMD.

Chemokine receptors are hypothesized to play roles in the pathogenesis of AMD, because they are capable of regulating the migration of immune and inflammatory cells, which contributes to the initiation and development of AMD. Aged CC chemokine receptor (Ccr) 2^{-/-} and its ligand Ccl2^{-/-} mice developed AMD-like features [20]. Ccr3 was also a target in preventing CNV in wet AMD by pharmacological blockade and genetic deletion [21]. The T280M allele of Cx3cr1 gene was associated with increased incidence of AMD [13]. The homozygous mutation of Cx3cr1 gene led to the development of AMD-like features in senescent mice [22]. The Ccl2^{-/-}/Cx3cr1^{-/-} double knockout (DKO) mouse line was an accelerated model of AMD [23]. However, recent studies raised some ambiguities about the role of these chemokine factors in the pathogenesis of AMD. Ccr3 did not mediate matrigel-induced CNV in rats or mice [24]. Deficiency of Ccl2 and Cx3cr1 did not appear sufficient to develop AMD phenotypes in aged mice [25, 26]. Additionally, AMD-like features in the Ccl2^{-/-}/Cx3cr1^{-/-} DKO mice were caused probably by retinal degenerations as a result of rd8 mutations in the Crb1 genes (Crb1^{rd8/rd8} or rd8) [27–29]. Hence, the roles of chemokine receptors in the pathogenesis of AMD require further investigation.

Mammalian genome encodes about 20–30 chemokine receptors, which belong to the family of G-protein coupled receptor. These chemokine factors can be grouped into four classes based on their cognate ligands (C, Cc, Cxc, Cx3c). Cxcr5 is a receptor member of the Cxc sub-family [30]. It is expressed constitutively or inducibly by various cell types, such as inflammatory cells, RPE, and neuronal progenitors. The B-cells and T-cells that express Cxcr5 can be attracted to the inflammatory sites by Cxcl13 [31, 32]. In uveitis, Cxcr5⁺ dendritic cells (DC) were attracted to the retina due to retina-specific auto-antigens: inter-photoreceptor retinol-binding protein and s-antigen [33]. The cultured microglia expressed Cxcr5, which was up-regulated in the activated state by lipopolysaccharide [34, 35]. Monocyte-derived DC, other leukocytes in the eye [33], and skin-derived DC expressed Cxcr5 [36]. Cxcr5 in radial glial cells regulated the regenerative neurogenesis response in zebrafish brain [37]. RPE attracted B-lymphocytes to sub-RPE in the primary intraocular lymphoma via Cxcl13 expression [38]. In humans, neuronal progenitor cells expressing Cxcr5, when exposed to Cxcl13, migrated across the blood-brain barrier [39]. However, the role of Cxcl13-Cxcr5 signaling pathway in age-related changes, such as AMD, has not been explored.

In this study, we present evidence supporting that Cxcl13-Cxcr5 signaling pathway may play a protective role in the RPE and retinal cells of aged mice and loss of Cxcr5 may lead to the pathogenesis of AMD. Cxcr5 expression was up-regulated in the retina and RPE of the old WT mice compared with the younger ones. Vascular and glial cells expressed Cxcr5 and Cxcl13 in mouse retina. Aged Cxcr5^{-/-} mice developed both early and late AMD-like features, such as drusen-like sub-RPE deposits, RPE atrophy, photoreceptor apoptosis, lipid droplets, lipofuscin granules, and NV-like lesion in the subretinal space. The protein levels of tumor necrosis factor-alpha (TNF- α) were increased in the RPE/choroid and retina of aged Cxc5^{-/-} mice. Subretinal immune cells, some of which contained macrophage/microglia marker F4/80 and RPE marker RPE65, increased in aged Cxcr5^{-/-} mice.

Materials and methods

Animals

The Cxcr5^{-/-} (KO) mice [B6.129S2(Cg)-Cxcr5^{tm1Lipp}/J] and C57BL/6 mice were bought from Jackson Laboratory. Aged C57BL/6 wild type (WT) control mice were obtained from National Institute of Aging (NIA, NIH). Both KO and WT mice were housed at the Wilmer Woods and Cancer Research Building Animal Facilities at Johns Hopkins Hospital, which are pathogen-free. The mice were fed with normal chow diets and provided with water ad libitum. The mice were anesthetized with ketamine hydrochloride (100mg/kg body weight) and xylazine (4mg/kg body weight). All the animal experiments in this study were specifically approved by the Institutional Animal Care and Use Committee (IACUC) of Johns Hopkins University School of Medicine and the guidelines of the Association for Research in Vision and Ophthalmology (ARVO) Statement for the use of animals in ophthalmic and vision research.

PCR genotyping

The tail genomic DNA was prepared with the lysis reagent (DirectPCR; Wiagen Biotech, Los Angeles, CA). The PCR protocol for the Cxcr5 gene genotyping was based on the instructions provided by Jackson Laboratory. Briefly, PCR amplification was performed with three primers: CGG AGA TTC CCC TAC AGG AC (common), GAT CTT GTG CAG AGC GAT CA (WT reverse), and AAT TCG CCA ATG ACA AGA CG (mutant reverse). The PCR products were separated by gel electrophoresis on a 1.5% agarose gel. The mice with 241-bp PCR amplicon were the homozy-gous for the Cxcr5 mutation (Cxcr5^{-/-}). The mice with 311-bp PCR amplicon were WT (Cxcr5^{+/+} or C57BL/6). The mice with both PCR amplicons were heterozygous (Cxcr5^{+/-}). The Crb1 gene genotyping was performed as described previously [28, 40]. The mice with 244-bp PCR product were homozygous rd8 mutants (Crb1^{rd8/rf8}, or rd8). The mice with 220-bp PCR product were Crb1 wild type (Crb1^{wt/wt}). The mice with both PCR products were heterozygous (Crc1^{rd8/+}).

Fundus examination with the retinal-imaging microscope

Mice were anesthetized as described above. Pupils were dilated with 1% tropicamide. Cornea was protected with transparent gonioscopic gel. Fundus examination was performed with Micron III retinal-imaging microscope (Phoenix Research Labs, Inc., Pleasanton, CA).

Immunofluorescence staining of sections and whole-mounts

Cryopreserved eye sections were air dried, fixed with 4% PFA, and then incubated with 10% goat serum (in PBS containing 0.25% Triton X-100) for 1 h. After washing with PBS, the specimens were incubated with the primary antibody (in PBS containing 0.05% Triton X-100 and 2% goat serum) at 4°C overnight. These primary antibodies were used: rabbit anti-Cxcr5/CD185

(1:200 dilution, Bioss, CA), rabbit anti-Cxcl13 (1:200, Thermo Fisher Scientific, Halethorpe, MD), rat anti-glutamine synthetase (GS, 1:200, BD Transduction Lab, Baltimore, MD), rabbit anti-active caspase 3 (1:200, cell signaling), mouse anti-CD11b (1:200, DSHB, Iowa), rat anti-GFAP (1:200, Thermo Fisher), rat anti-CD31 (1:200, BD Biosciences). After wash with PBS for 3 times (10min/time), specimens were incubated with the appropriate secondary antibodies conjugated with Alexa Fluor 488 or 594 (1:1000, Jackson Immuno Research Laboratories) at room temperature for 1 h. For staining with whole-mounts, the RPE/choroid tissues were incubated with 1% Triton-X 100 and dimethyl sulfoxide (DMSO; TD buffer in PBS) at 4°C overnight and then incubated with the primary antibody at 4°C overnight. The three primary antibodies (in TD buffer) were used: rat anti-ZO-1 (1:200, Santa Cruz, Dallas, Texas). Following wash with PBS, the specimens were incubated with the appropriate secondary antibodies at 4°C overnight. DAPI acted as a counter stain. The stained specimens were observed and imaged with the Leica LSM510 scanning confocal microscopy system.

Toluidine blue, Hematoxylin and Eosin (H&E) staining

One-micron semithin sections were cut with a Reichert Ultracut S microtome (Leica Microsystems Inc, IL, USA), stained with 1% toluidine blue, and examined with a light microscope. For H&E staining, the sections were incubated for 1 min with Harris Hematoxylin (Sigma) and washed for 5 min with running tap water. After staining with 0.5% Eosin for 20 s and washing with distilled water, the specimens were dehydrated with a series of gradient ethanol and then mounted with xylene-based mounting media for microscope examination.

Oil Red O staining

Cryopreserved sections were incubated with 0.5% Oil Red O (dissolved in 1,2-iso-propanol) for 15 min at 60°C, differentiated in 85% 1,2-iso-propanol for 5 min, and rinsed in distilled water twice (5 min/time). The sections were then mounted in aqueous mounting media for photodocumentation.

Transferase-mediated dUTP nick-end labeling (TUNEL) assay

Apoptotic cells in retinal tissue were detected by TUNEL assay using ApopTag Red In Situ Apoptosis Detection Kits (Millipore, Billerica, MA) according to the manufacturer's protocols. Briefly, cryopreserved eye sections were collected and fixed as described above. Tissue sections were post-fixed with the mixture of ethanol: acetic acid (2:1) at -20°C for 5 min, washed three times with PBS and then immerged in equilibration buffer for 1min. After removal of the equilibration buffer, the sections were incubated with TUNEL working strength TdT enzyme reaction mixture at 37°C for 1 h, followed by incubation with anti-digoxigenin (conjugated with rhodamine) at room temperature for 30 min. DAPI was used to counterstain. TUNELpositive nuclei were visualized and imaged with the Leica LSM510 scanning confocal microscopy system.

Transmission electronic microscopy (TEM)

Eyes were enucleated and fixed with 2.5% glutaraldehyde and 2.5% paraformaldehyde (in 0.1M cacodylate buffer, pH 7.4) for TEM. The anterior segment and vitreous humor were removed. The eyecups with the retina, RPE and choroid were fixed with 1% osmium tetroxide in 0.1M cacodylate buffer (pH7.4). The fixed eyecups were dehydrated with gradient alcohols and embedded in Poly/Bed 812 resin. 70-nanometer ultrathin sections were cut with a Leica

EM UC 7 microtome and stained with uranyl acetate and lead citrate. The stained specimens were analyzed with a Hitachi H-7600 TEM instrument (Hitachi Co. Ltd., Tokyo, Japan).

Real-time quantitative polymerase chain reaction (QPCR)

Total RNA from mouse tissues (retina or RPE/choroid) was isolated using an RNeasy Mini Kit (Qiagen, Valencia, CA), with on-column DNA digestion by RNase-free DNase (Qiagen). cDNA was synthesized using a High Capacity cDNA Reverse Transcription kit (Applied Biosystems Inc., Foster City, CA). Each real-time PCR reaction consisted of 9 µl of cDNA template, 10 µl of Taqman Fast Universal PCR Master Mix (ABI), and 1 µl of ABI's pre-mixed primers and Taqman MGB (minor groove binder) probe set on a StepOne Plus Thermocycler (ABI) for 40 cycles (94°C for 15 s, 60°C for 20 s) after an initial 20 s of incubation at 94°C. The percentage change in expression of each gene was calculated using the comparative Ct method, with cyclophilin A (PPIA) as internal control. Primer sequences for Cxcr5 were catgggctccatcacataca (forward) and gtgcctctccaggattacca (reverse).

Western blots (WB) analysis

WB was performed as previously described with some modifications [41]. Dissected mouse retina or RPE/choroid was sonicated in cold RIPA buffer containing FAST Protease Inhibitor (Sigma). Protein content from the retina or RPE/choroid was quantified using the Bio-Rad DC Protein Assay kit (Hercules, CA). 5–20 µg protein per lane was separated by 4–12% Bis-Tris SDS-PAGE (Life Technologies) and transferred to 0.2 µm pore size nitrocellulose membranes. Membranes were blocked with 5% non-fat milk at room temperature for 1 h and then incubated overnight at 4°C with the following primary antibodies: anti-Cxcr5 (1:500, Bioss), anti-ZO-1 (1:500, DSHB), anti-TNF- α (1:500, Janssen, PA), anti-GAPDH (1:2500, Abcam), and anti- β -actin (1:2500, Cell Signaling) followed by incubation with horseradish-peroxidase (HRP)-conjugated secondary antibody (1:4000; Cell Signaling) for 1 h at room temperature. Signal was detected by enhanced chemiluminescence (ECL) using SuperSignal West Pico or Femto kit (Thermo Scientific) and GE Healthcare's ImageQuant LAS 4010 Digital Imaging System (Pittsburgh, PA). Densitometry was performed using Image J (NIH, Bethesda, MD).

Electroretinography (ERG)

ERG recording was performed with a UTAS system (LKC Technologies, Gaithersburg, MD) on 17-month-old WT and KO mice. The ERG procedures were in accordance with the standard protocols and the manufacturer's manual. Briefly, mice were dark-adapted overnight prior to scotopic ERG. After the pupils were dilated with a 0.1% Tropicamide, the mice were anesthetized and placed on a platform. A gold loop filament was contacted with the cornea and acted as the positive electrode. One needle was subcutaneously inserted into the anterior scalp between the ears and served as the reference electrode. Another needle was inserted underneath the skin near the tail and served as the ground electrode. A LKC ganzfeld illuminator stimulated the eyes for electrical impedance. Ten scotopic ERGs were recorded for each of the six intensity levels of flashlight ranging from -30 to 10dB with an 8dB interval. The 10 values were averaged using the UTAS signal averaging system. The amplitude of a-wave from scotopic ERG was measured from the baseline to the negative peak, which demonstrated the functions of rod photoreceptors. The amplitude of b-wave was measured from the trough of a-wave to the peak of b-wave, indicating the functions of inner retina.

Statistical analysis

Statistical comparisons were made using analysis of variance (ANOVA) or a linear mixed model (for ERG data) [42]. The non-parametric Mann-Whitney U-test was performed to determine the significance level between two groups (for quantification data with Real-time PCR and WB). P<0.05 was designated as being statistically significant.

Results

Increased Cxcr5 gene expression in the retina and RPE of aged C57BL/ 6 WT mice

In one previous report, we compared the cytokine profile between the CNV, which was induced by laser injury in adult C57BL/6 mice, and periphery tissue (without or little NV) using the method of laser capture microdissection (LCM) [43]. We found that Cxcr5 gene expression level was higher in the central CNV than the periphery, suggesting the co-relation of Cxcr5 with NV in the laser-induced CNV model [44]. In the present study, we further examined Cxcr5 gene expression in the retina and RPE/choroid of the old and young C57BL/6 WT mice. QPCR indicated that Cxcr5 mRNA levels were increased 1.9 fold in retina of the 22-month-old mice as compared to 2-month-old mice (p = 0.004, n = 4), and 2.9 fold to the 15-month-old mice (p = 0.002, n = 4) (Fig 1A). Using an anti-Cxcr5 antibody (see S1 Fig for its specificity), we performed WB and densitometry analysis. The results revealed that Cxcr5 protein levels were increased i) 1.8 fold in the retina of 22-month-old mice as compared to 2-month-old mice (n = 3, p = 0.008) and 1.4 fold to the 15-month-old mice (p = 0.035, n = 3) (Fig 1B & 1D), and ii) 1.6 fold in RPE/choroid of the 22-month-old mice as compared to 2-month-old mice (p = 0.036, n = 3), and 2.1 fold to 15-month-old mice (p = 0.026, n = 3) (Fig 1C & 1E). The Cxcl13 mRNA level, however, was not significantly increased in retina along aging (data not shown).

Immunofluorescence staining was performed to examine retinal cells that express Cxcr5 and Cxcl13. Immunoreactivity for Cxcr5 localized in outer plexiform layer (OPL), inner nuclear layer (INL), inner plexiform layer (IPL), and ganglion cell layer/nerve fiber layer (GCL/NFL) in mouse retina (Fig 1F). Double staining with anti-Cxcr5 and anti-CD31 con-firmed Cxcr5 expression in vascular cells in the adult (2 months) mouse retina. In aged mouse retina (e.g., 22 months), glial cells predominantly expressed Cxcr5, which were indicated by co-localization of Cxcr5 and lectin, CD11b, or GFAP (S2 Fig). Immunoreactivity for Cxcl13 localized in OPL, IPL, and GCL/NFL in adult mouse retina. The cellular distribution of Cxcl13 looked like vasculatures in OPL and Mller glial cells (MGC) in IPL and GCL/NFL (S3A Fig). Cxcl13 expression in vascular cells was reported previously [45]. MGC identity was identified with the marker GS, which co-localized with Cxcl13 in the inner retina (S3C–S3E Fig). In aged wild type mouse retina (15 months), Cxcr13 was also expressed by some other cell types, especially in the inner part of inner nuclear layer (INL), where amacrine cells reside (S3C Fig). In aged Cxcr5^{-/-} mouse retina (15 months), Cxcl13 had more profound expression in the process of MGC (S3B Fig).

Fundus abnormalities in aged Cxcr5^{-/-} mice

Increased Cxcr5 gene expression along aging and its retinal cellular distribution suggest that Cxcr5 itself may play a role in the homeostasis of aged eye and its loss may be implicated in age-related pathologies, such as AMD. To explore this possibility, Cxcr5^{-/-} mice were obtained from the Jackson Lab. The genotypes of Cxcr5 heterogeneous and homogenous mutations were confirmed by PCR (Fig 2A). As rd8 mutation is known to contaminate the founder



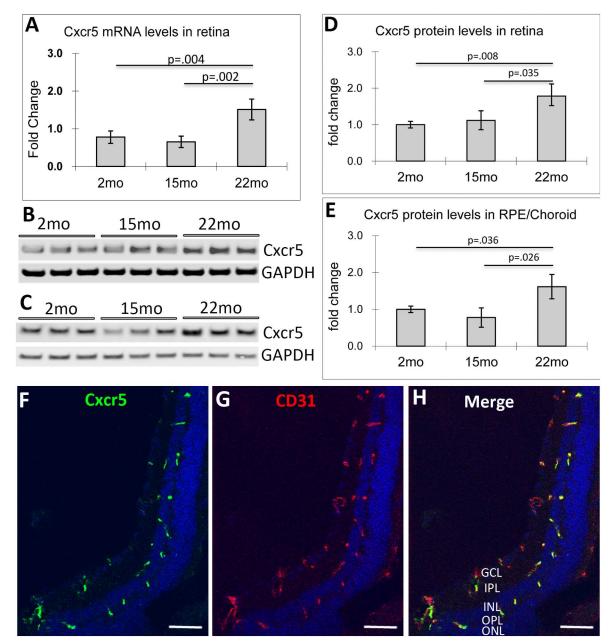

Fig 1. The increased Cxcr5 gene expressions (mRNA and protein) in the retina and RPE of aged mice. (A) Real-time PCR for Cxcr5 mRNA levels in retina. The normalized value at the age of 2 months acted as the baseline, with which the other two points (15 and 22 months) compared. The results were expressed as the mean fold change against the baseline value $(\pm SD, n = 4)$. (**B and C**) Western blots (WB) for Cxcr5 protein levels in retina (**B**) and RPE/choroid (**C**). (**D & E**) WB Quantification of retina (**D**) and RPE/choroid (**E**). The normalized optical density ratio of Cxcr5 and GAPDH at the age of 2 months acted as a baseline value, with which the other two pointes (15 and 22 months) compared. The results were expressed as the mean fold change against the baseline value ($\pm SD, n = 3$). (**F and G**) Double Immunofluorescence staining of Cxcr5 (**F**) and CD31 (**G**) in mouse retina. The merged image (**H**) demonstrated the co-localization of Cxcr5 and CD31. The sections were prepared from adult (2 months old) C57BL/6 wild type mice. GCL: ganglion cell layer; IPL: Inner plexiform layer; INL: inner nuclear layer; OPL: outer plexiform layer; ONL: outer nuclear layer. Scale bar: 50 µm.

doi:10.1371/journal.pone.0173716.g001

mouse lines from some vendors, leading to eye phenotypes [28, 40], Crb1 gene genotyping analysis was performed to determine if the Jackson Cxcr5^{-/-} mice had the rd8 mutation. The results corroborated that this mouse line did not have the rd8 gene mutation (Fig 2B).



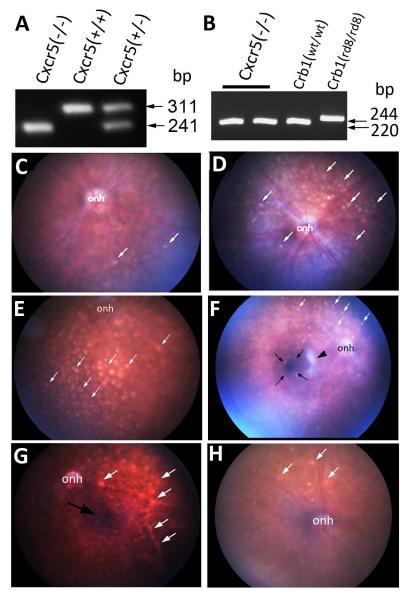

Fig 2. Fundus abnormalties in aged Cxcr5^{-/-} **mice.** (**A**) PCR genotyping results for Cxcr5 gene. (**B**) PCR genotyping results for Crb1 gene.(**C**-**H**) Representative fundus images of Cxcr5^{-/-} mice at the ages of 5 months old (**C**), 9 months old (**D**), 12 months old (**E**), 17 months old (**F**), 22 months old (**G**), and the 22-month-old C57BL/6 wild type (WT) control mice (**H**). White arrows (**C**-**H**) denoted drusen-like spots. Black arrows (**F & H**) denoted the possible hyperpigmentation. Black arrowhead (**F**) denoted the possible hyperpigmentation. onh: optical nerve head. Four to eight mice from each group were used for retinal fundus imaging analysis.

doi:10.1371/journal.pone.0173716.g002

Fundscopic examination with Micron III imaging system was performed to see whether there are fundus abnormities in aged $Cxcr5^{-/-}$ mice. Numerous white spots, which looked like drusen in human AMD, were present in fundus of aged (9 monthsold) $Cxcr5^{-/-}$ mice, but only a few white spots were observed in adult (5 months old $Cxcr5^{-/-}$ mice, (Fig 2C & 2D). These apparent deposits became worse as the mice got older (Fig 2E–2G). For example, the spots enlarged; some of them fused together. Aged $Cxcr5^{-/-}$ mice appeared to develop RPE abnormities, as indicated by the hyper-/hypo-pigmented RPE areas. The aged WT control mice, however, developed no or very few spots (Fig 2H).

Histopathological and ultra-structural changes in the RPE and BM of aged Cxcr5^{-/-} mice

Histopathological changes in the RPE and BM of aged Cxcr5^{-/-} mice was examined with the sections stained with toluidine blue or H & E. As shown in Fig.3A, the drusen-like deposits were present in the sub-RPE between RPE and BM. The dome-shaped appearance, focal deposition, and sub-RPE location suggested these deposits in aged Cxcr5^{-/-} mice were similar to the drusen seen in human AMD. In addition to drusen-like deposits, abnormal BM and sub-RPE

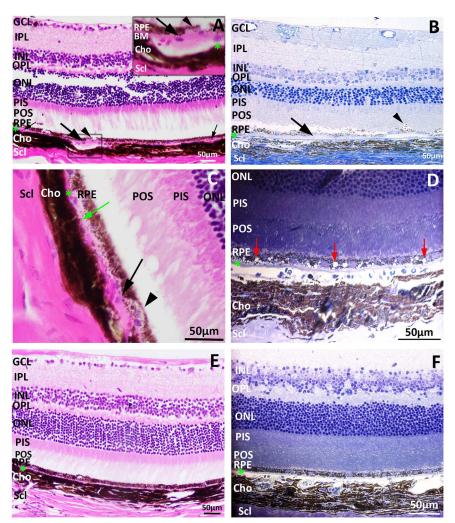

Fig 3. Drusen-like, sub-RPE deposition, and RPE vacuolization in aged Cxcr5^{-/-} mice. Retinal cross sections were prepared from 17-month-old Cxcr5^{-/-} mice (**A**-**D**) and C57BL/6 WT control mice (**E** and **F**). Cryopreserved sections were stained with H & E (**A**, **C**, and **E**). Plastic sections were stained with toluidine blue (**B**, **D**, and **F**). (**A**) Drusen-like deposits. Large arrows indicated the dome-shaped drusen-like deposits between the RPE and Bruch's membrane (BM, green asterisks). Small arrows indicated the two small drusen-like deposits. Inset showed the drusen-like deposits in the box. Arrowheads indicated the degenerated RPE. (**B**) Sub-RPE deposits (arrows) and RPE distention into the subretinal space (arrowhead). (**C**) BM degeneration (green arrow), BM thickening (black arrow), and RPE atrophy (arrowhead). (**D**) Numerous vacuoles in RPE (red arrows). (**E and F**) H & E-/ toluidine blue-stained sections from the WT control mice. Three to five mice from each group were used. GCL: ganglion cell layer; IPL: Inner plexiform layer; INL: inner nuclear layer; OPL: outer plexiform layer; ONL: outer nuclear layer; PIS: photoreceptor inner segment; POS: photoreceptor outer segment; RPE: retinal pigment epithelium; Cho: choroid; Scl: sclera. Green asterisk: Bruch's membrane (BM).

doi:10.1371/journal.pone.0173716.g003

basal depositions were also observed in aged Cxcr5^{-/-} mice: Fig <u>3B</u> showed extended sub-RPE basal deposits; Fig <u>3C</u> showed abnormal BM in aged Cxcr5^{-/-} mice (degeneration and thickening). Drusen-like deposits, abnormal BM, and sub-RPE basal depositions were associated with RPE degeneration (Fig <u>3A</u> and <u>3C</u>) or distension (Fig <u>3B</u>). Additionally, many RPE cells were vacuolated in aged Cxcr5^{-/-} mice (Fig <u>3D</u>). However, it is important to note that RPE vacuolization in human AMD is actually quite rare and not considered a phenotypic feature of the disease [46], though it has been reported in mouse models of AMD. No apparent abnormalities were observed in the RPE and BM of aged WT control mice and adult Cxcr5^{-/-} mice (Fig <u>3E</u> and <u>3F</u>).

TEM analysis was applied to reveal ultra-structural changes of the RPE abnormalities observed with light microscope. RPE of adult (5 months old) Cxcr5 KO mice appeared normal: well-organized basal infolding, no vacuoles, nor sub-RPE deposits (Fig 4A). Aged KO mice, however, developed various abnormities. 1) Copious vacuoles with membranous debris were present in RPE (Fig 4B). 2) Electron dense material was deposited on the basal cytoplasm of RPE and associated with disorganized and reduced basal infolding (Fig 4C). 3) Melanosomes were frequently present in the basal cytoplasm of KO mice (Fig 4D), but were apically localized in the WT control mice of same age. 4) Phagosomes with photoreceptor segments were present inside RPE (Fig 4E). 5) Abnormal photoreceptor segments have also been identified (Fig 4F).

Increased lipid droplets, lipofuscin granules, and IgG in aged Cxcr5^{-/-} mice

17-month-old WT and KO mice were examined for lipofuscin deposits and lipid droplets. Oilred-O (ORO) staining revealed that lipid droplets were present in the subretinal space, RPE, and choroid of the KO mice, but not the WT mice (compare Fig 5A and 5B). It is worth noting that the ORO staining pattern in aged KO mice looks different from that observed in aged human BM, which is more diffuse than focal [47]. Lipofuscin granules were deposited in RPE and choroid, particularly in the cavities of choriocapillaris (Fig 5C & 5D). Furthermore, WB and densitometry analyses revealed that IgG was significantly increased in RPE/choroid (but not retina) of the KO mice, compared with the age-matched WT control mice (Fig 5E–5H).

RPE atrophy in aged Cxcr5^{-/-} mice

17-month-old Cxcr5^{-/-} mice were further analyzed for RPE atrophy. Funduscopic examination found the large sharply demarcated atrophic RPE area or geographic atrophy (GA, Fig 6A). The tight junction ZO-1 protein in RPE was significantly reduced in aged Cxcr5^{-/-} mice, compared with the age-matched WT mice (Fig 6B). Further immuofluorescence staining showed that ZO-1 was localized along with the plasma membrane of RPE and the hexagonal grid was well organized on RPE surface of the WT mice (Fig 6C). However, ZO-1 was aberrantly localized in RPE of the aged Cxcr5^{-/-} mice (Fig 6D).

Photoreceptor degeneration in aged Cxcr5^{-/-} mice

There was about 20% reduction in the ONL thickness of 17-month-old Cxcr5 KO mice, compared with WT control mice: 44.4 ± 6.5 micron for the WT and 37.9 ± 4.4 micron for the KO (p = 0.003, n = 5) (Fig 7A, 7B and 7G). Photoreceptor nuclear layers were also reduced: 10–12 layers for the WT mice and 7–9 layers for the KOs (p = 0.02, n = 5). TUNEL stain indicated that apoptotic cells were significantly higher in the KO mice than the WT controls: 20 ± 5 TUNEL (+) cells/mm² for the WT mice and 83 ± 10 TUNEL (+) cells/mm² for the KOs (Fig 7C, 7D and 7F). Active Caspase-3 stain further confirmed that photoreceptors underwent apoptotic cell death in aged Cxcr5^{-/-} mice (Fig 7E). A-wave measurement of Scotopic ERG recording indicated

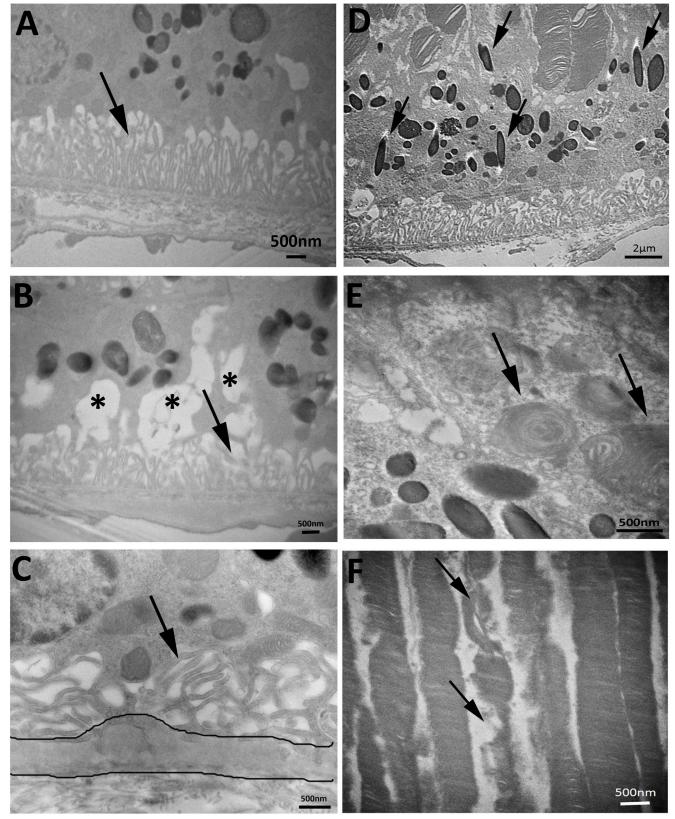

Fig 4. RPE ultra-structural changes in aged Cxcr5^{-/-} mice. (A) RPE of the adult (5 months old) Cxcr5^{-/-} mice. Arrows indicated normal RPE basal infolding. **(B)** RPE vacuoles with membranous debris inside (asterisks) and reduced basal infolding (arrow). **(C)** Disorganized basal

PLOS ONE

infolding (arrows) and sub-RPE basal deposits (between the two lines). (D) Melanosomes in basal cytoplasm of RPE (arrows). (E) Phagosomes with photoreceptor outer segments (arrows) in RPE. (F) Abnormal photoreceptor outer segments (arrows). Representative images from four mice were used for the demonstration of each abnormality.

doi:10.1371/journal.pone.0173716.g004

that rod photoreceptor function was impaired in response to high flash intensity (10 dB) in aged Cxcr5^{-/-} mice, compared with the age-matched WT mice(Fig 7H). There were not significantly differences in b-wave amplitude between the aged WT and KO mice (Fig 7I).

Increased immune cells in the subretinal space of aged Cxcr5^{-/-} mice

Cxcr5 can regulate the trafficking of immune cells in lymphatic system [31] and neuronal progenitors in central nervous system [39]. We hypothesize that Cxcr5 regulates the migration and infiltration of immune and/or inflammatory cells in the eye. Light microscopic examination found that the increased cell accumulations in the subretinal space of aged Cxcr5^{-/-} mice. This was, however, rarely observed in the WT mice of same age (Fig 8A & 8B). Higher-resolution TEM images showed that the infiltrated cells had the appearance of immune and inflammatory cells (Fig 8C & 8D). Immunofluorescence staining with the RPE/choroid wholemounts revealed that the cells were immunopositive for F4/80, a maker for microglia/macrophage. Further double staining revealed that a portion of these immune and inflammatory cells contained RPE cell marker RPE65 (Fig 7E–7G). Why these sub-retinal cells contain both macrophage/microglia marker and RPE marker needs to be further investigated.

Increased TNF- α protein in the RPE/choroid and retina of aged Cxcr5^{-/-} mice

Finally, we examined the protein levels of $TNF-\alpha$, which is a multifunctional pro-inflammatory cytokine and plays a critical role in apoptosis and necroptosis [48, 49]. The total proteins were prepared from the RPE/choroid and retina proteins of 4-month-old WT, 4-month-old KO, 17-month-old WT, and 17-month-old KO and then were utilized for WB analyses. As shown in Fig 9A, TNF- α protein levels in RPE/choroid varied from undetectable to moderate among three individual mice of the first three groups, but they were more consistent and robust in mice of the17-month-old KO group than the other three. Densitometry analysis (Fig 9C) indicated that the protein levels of TNF- α were not significantly different between the 4-month-old WT and the 4-month-old KO (the mean OD ratio of TNF- α and β -actin: 0.59 ± 0.51 for the WT; 0.89 ± 0.29 for the KO; p = 0.42; n = 3) as well as between the 4-month-old WT and the 17-month-old WT (the mean OD ratio: 1.03 ± 0.73 for the WT; p = 0.85; n = 3). The difference was significant between the 4-month-old KO and the 17-month-old KO (the mean OD ratio: 2.37 ± 0.16 for the 17-month-old KO; p = 0.036; n = 3) as well as between the 17-month-old WT and the 17-monthold KO (p = 0.0016; n = 3). Total protein abundance was evidently lower in retina than RPE/choroid: WB did not or barely detected TNF- α in the young WT and young KO groups as well as the old WT group, but TNF- α protein was increased in the old KO group (Fig 9B). Further densitometry analysis confirmed the significant difference between the old KO and the other three animal groups: the mean OD ratio of TNF- α and β -actin was 0.19 ± 0.16 for young WT, 0.13 ± 0.15 for old WT, 0.02 ± 0.008 for young KO, and 1.60 ± 0.78 for young KO (p = 0.002 vs. young KO; p = 0.03 vs. old WT),.

Discussion

The chemokine receptor Cxcr5 has been received little attention in the eye. Our study provides insights into the role of Cxcr5 in the RPE and retinal cells of aged eye and the relation of its

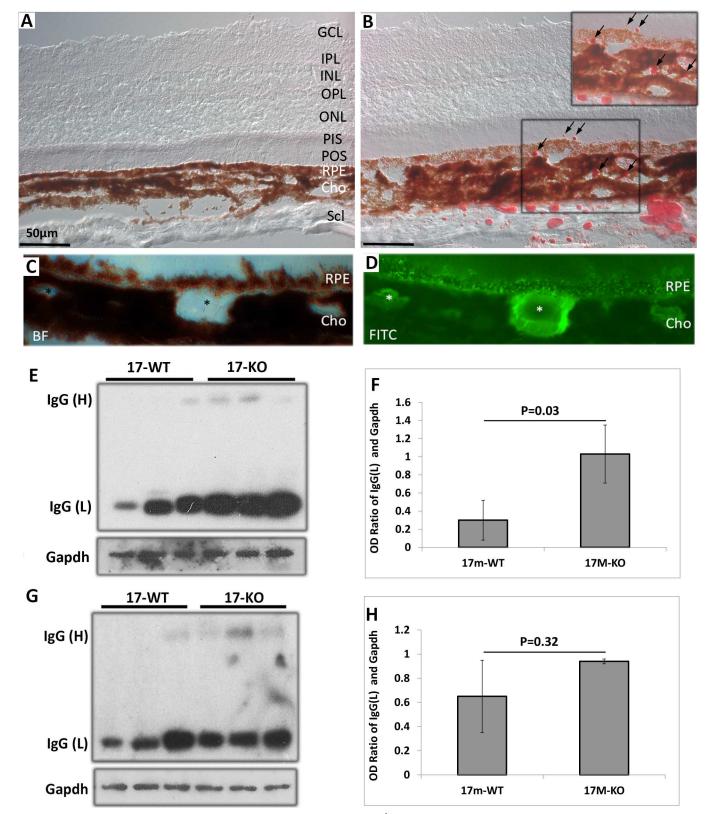

Fig 5. lipid droplets, lipofuscin granules, and increased IgG in aged Cxcr5^{-/-} mice. 17-month-old C57BL/6 WT mice and Cxcr5 KO mice were used. (**A & B**) Oil Red O staining of the WT mice (**A**) and the KO mice (**B**). Arrrows (**B**) indicated lipid droplets in sub-retinal space, RPE, and choroid. (**C and D**) Bright-field micrograph and lipofuscin granules in RPE and choroiod. BF: bright field channel. FITC: fluorescin channel. (**E and G**) WB

PLOS ONE



results of RPE/choroid (E) and retina (G). Anti-mouse IgG secondary antibody was incubated with protein blots, which were not incubated with any primary antibody, to examine the endogenous IgG. Gapdh acted as protein loading controls. The upper bands were about 55KD IgG heavy chain or IgG (H). The lower bands were about 25KD IgG light chain or IgG (L). (F and H) IgG (L) WB quantificationfor RPE/choroid (F) and retina (H). GCL: ganglion cell layer; IPL: Inner plexiform layer; INL: inner nuclear layer; OPL: outer plexiform layer; ONL: outer nuclear layer; IS: inner segment; OS: outer egment; RPE: retinal pigment epithelium; Cho: choroid; ScI: scIera.

doi:10.1371/journal.pone.0173716.g005

gene deletion to the pathogenesis of AMD. Cxcr5 gene expressions (mRNA and protein) were increased in the retina and RPE/choroid of old WT mice as compared to the younger ones. Vascular and glial cells expressed Cxcr5 and its ligand Cxcl13 in mouse retina. Drusen-like sub-RPE deposits were present in aged Cxcr5^{-/-} mice. Lipofuscin granules and lipid droplets were deposited in the subretinal space, RPE and choroid of aged Cxcr5^{-/-} mice. Subretinal

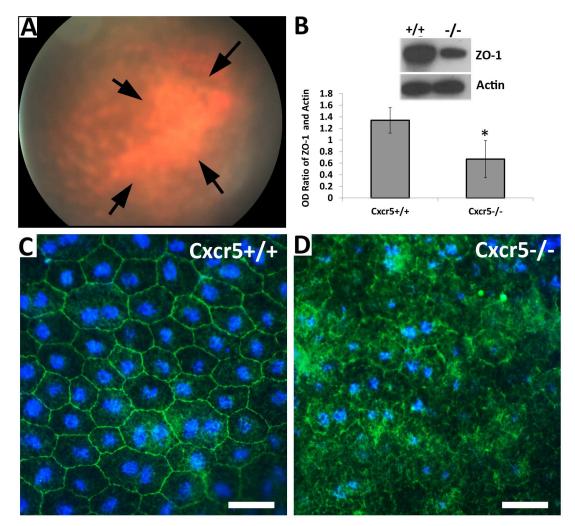

Fig 6. RPE atrophy in aged Cxcr5^{-/-} mice. (A) Retinal fundus image displayed the changes suggestive of geography atrophy in the 17-month-old Cxcr5^{-/-} mice. Arrows indicated the large demarcated atrophic RPE area. (**B**) Western blots (top) showed that ZO-1 protein was reduced in aged Cxcr5^{-/-} mice, compared with the age-matched WT mice. Densitometry analysis (bottom) indicated ZO-1 protein was significantly reduced in the KO as compared to the WT. The values were the mean optical density (OD) ratio of ZO-1 and Actin (± SD; n = 3). * denoted p<0.05. (**C and D**) Immunofluorescence (IF) staining results revealed the ZO-1 (+) hexagonal grid was well organized in the RPE/choroid whole-mounts of the WT mice (**C**), but disorganized in the Cxcr5^{-/-} mice (**D**). Three 17-month-old C57BL/6 WT mice and Cxcr5^{-/-} mice were used for IF analysis.

doi:10.1371/journal.pone.0173716.g006

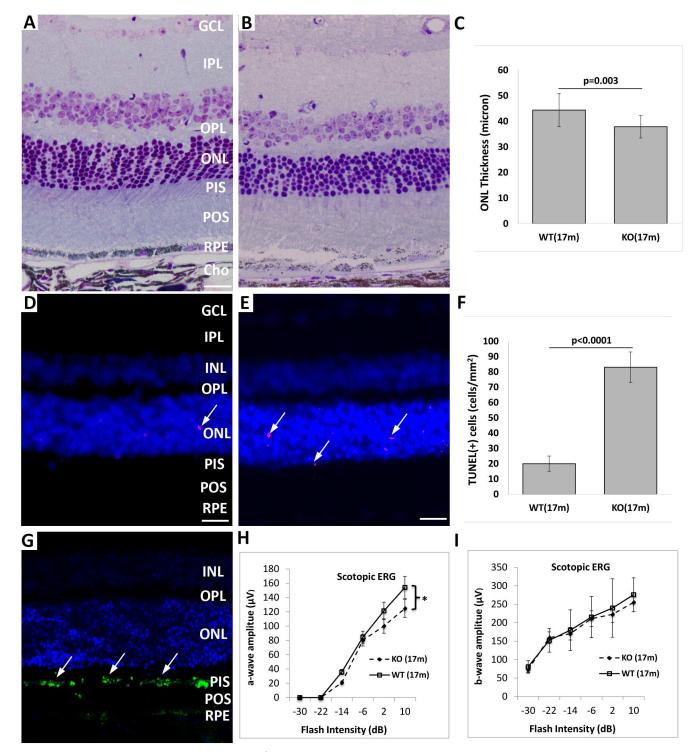

Fig 7. Photoreceptor degeneration in aged Cxcr5^{-/-} mice. 17-month-old C57BL/6 WT mice and Cxcr5 KO mice were used. (**A and B**) Representative toludin blue-stained images of the WT mice (**A**) and the KO mice (**B**). (**C**) Quantification of ONL thickness. The superior retinal areas that were near optical nerve head approximately 100 micron were used for ONL thickness measurement. The values were the mean (\pm SD; n = 10). (**D and E**) Representative TUNEL staining images of the WT mice (**C**) and the KO mice (**D**). Arrows indicated the TUNEL (+) cells in ONL layer. (**F**) Quantification of TUNEL (+) cells (mean \pm SD; n = 6). (**G**) Representative active Caspase-3 staining images of the KO mice. The merged picture with DAPI staining showed the localization of the active caspase-3 in photoreceptor inner segments. Arrows indicated active Caspase-3 staining signals. (**H and I**) A-wave (H) and b-wave (I) amplitudes of scotopic ERG. The values were the mean (\pm SD; n = 10). * denoted p <0.05. GCL: ganglion cell layer; IPL: Inner plexiform layer; INL: inner nuclear layer; OPL: outer plexiform layer; ONL: outer nuclear layer; PIS: photoreceptor inner segment; POS: photoreceptor outer segment; RPE: retinal pigment epithelium.

doi:10.1371/journal.pone.0173716.g007

PLOS ONE

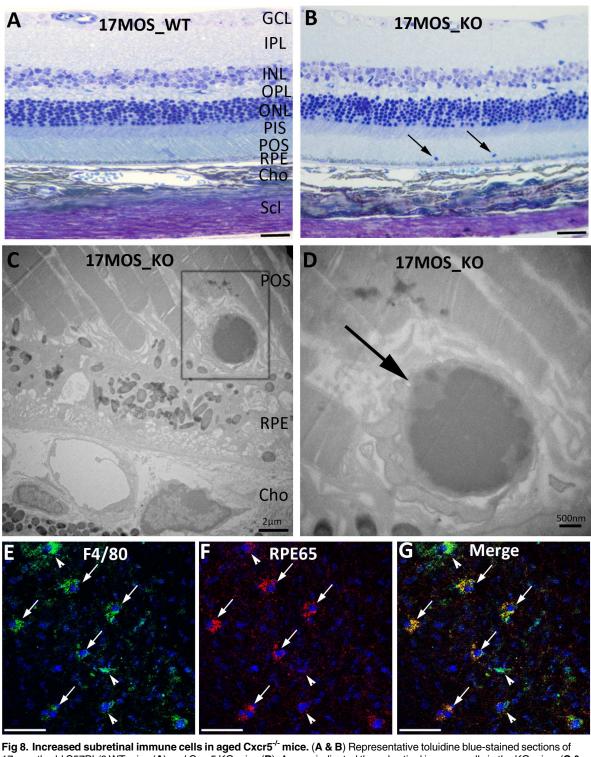

Fig 8. Increased subretinal immune cells in aged Cxcr5^{-/-} **mice.** (**A & B**) Representative toluidine blue-stained sections of 17-month-old C57BL/6 WT mice (**A**) and Cxcr5 KO mice (**B**). Arrows indicated the subretinal immune cells in the KO mice. (**C & D**) Transmission electron microscope (TEM) image of the photoreceptor outer segment/RPE/choroid interface (**C**) and higher-resolution TEM image of the subretinal immune cells in the box (**C**). Arrow (**D**) indicated the subretinal immune cells. (**E-G**) Dual labeling of macrophage/microglia marker F4/80 and RPE marker RPE65 with the RPE/choroid whole-mounts from the KO mice: F4/80 (**E**), RPE65 (**F**), and the merged (**G**). Arrows indicated the cells that were immune positive for both markers. Arrowheads indicated the cells that were immune positive for F4/80, but negative or had less staining intensity for RPE65. Scale bar: 50µm. GCL: ganglion cell layer; IPL: Inner plexiform layer; INL: inner nuclear layer; OPL: outer plexiform layer; ONL: outer nuclear layer;

PIS: photoreceptor inner segment; POS: photoreceptor outer segment; RPE: retinal pigment epithelium; Cho: choroid; ScI: sclera.

doi:10.1371/journal.pone.0173716.g008

immune and inflammatory cells were increased in aged $Cxcr5^{-/-}$ mice. A portion of these subretinal cells (about 46%) contained both macrophage/microglia marker F4/80 and RPE marker RPE65. The protein levels of TNF- α were up-regulated in the RPE/choroid and retina of old $Cxcr5^{-/-}$ mice. Additionally, spontaneous NV-like lesions developed in the subretinal space of aged $Cxcr5^{-/-}$ mice (S4 Fig). The numbers of eye/mice that were examined and had AMD-like pathological features were summarized in Table 1.

Despite these findings some questions remain to be addressed. First, are the white spots in aged Cxcr5^{-/-} mice similar to the drusen in AMD patients? Lipids and lipofuscin deposits in the subretinal space, RPE and choroid may contribute to these deposits, which were observed with the retinal fundus imaging. Another contributor might be the increased microglia/macrophage that accumulated to the sub-retinal space, as was shown in aged Cx3cr1^{-/-} mice [22]. Additionally, the sub-RPE deposits were observed with light microscope and TEM (Figs <u>3B</u> and <u>4C</u>). More importantly, the dome-shaped hard drusen-like deposits were identified on cross sections (Fig <u>3A</u>). Also, whether they are comparable drusen in human AMD needs to be determined. The molecular compositions of drusen in AMD subjects, such as CFH, apoE and crystalline [50] can be used for further characterization (e.g., by immunohistochemistry and immunofluorescence). Second, what are the mechanisms regulating retinal cell death (e.g., photoreceptor and RPE) in aged Cxcr5^{-/-} mice? Apoptosis is known to regulate photoreceptors

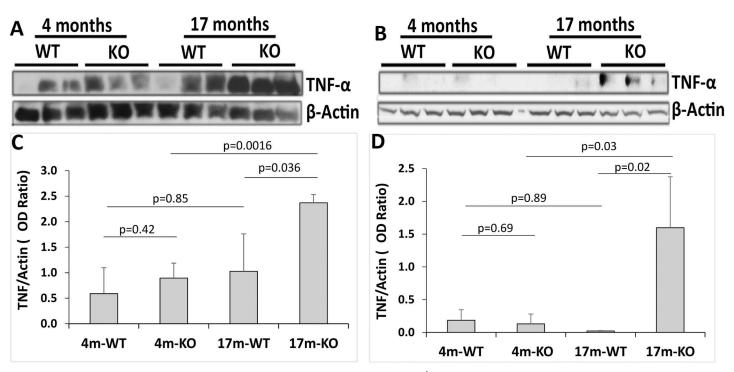

Fig 9. Increased protein levels of TNF- α in the RPE/choroid and retina of aged Cxcr5^{-/-} mice. (A and B) Western blots (WB) of TNF- α and β -actin with the RPE/choroid (A) and retina (B). The RPE/Choroid and retinal protein samples from three individual mice were used for each group. Protein blot was first probed by anti-TNF- α antibody. After stripping and washing, the same blot was re-probed by anti- β -actin antibody. (C and D) WB quantification of RPE/choroid (C) and retina (D). The results were the mean optical density (OD) ratio of TNF- α and β -actin (± SD; n = 3). 4/17m-WT = 4/17-month-old C57BL/6 wild type mice. 4/17m-KO = 4-month-old Cxcr5 knockout mice.

doi:10.1371/journal.pone.0173716.g009

Pathology	Method	Eye/mouse # (Examined)	Eye/mouse # (Pathology)
RPE atrophy	Fundus Exam	10/5	3/3
RPE vacuoles	H&E stain	5/5	4/4
drusen-like deposits	H&E stain	5/5	3/3
NV-like lesion	H&E stain	5/5	2/2
RPE basal deposits	TB stain	5/5	2/2
Lipid droplets	ORO stain	5/5	3/3
Lipofuscin	FM	5/5	3/3
ZO-1 degradation	WB & IF	5/5	3/3
Phr apoptosis	TUNEL	5/5	3/3
Subretinal immune cells	IF & FM	5/5	3/3

Table 1. Summary of pathology, method, and eye/mouse numbers that were examined and had age-related pathologicalcha	anges.
---	--------

17-month-old Cxcr5^{-/-} mice were used for calculation. GA: geographic atrophy. ORO: oil red O. NV-neovascularization. FM: fluorescence microscope. IF: immunofluorescence. Phr: photoreceptor. RPE: retinal pigment epithelium. TB: toluidine blue. WB: Western blots.

doi:10.1371/journal.pone.0173716.t001

and RPE cell death in dry AMD. Recent studies have shown that programmed necrosis or necroptosis mediated by TNF- α and RIPK3 is the underlying mechanism for RPE death induced by double strand RNA in vivo [49] and oxidative stress in vitro [51]. It remains unclear whether apoptosis, necropotosis, or both control RPE death in the aged Cxcr5^{-/-} mice. Third, are complement and inflammasome activated? And if so, how much do they contribute to the AMD pathogenesis in aged Cxcr5^{-/-} mice? Genetic analysis (e.g., CFH gene) studies [7–9] have revealed that the activation of complement alternative pathway significantly contributes to the pathogenesis of AMD. Inflammasome mediated by Caspase1-NRLP3 signaling pathway is activated in the RPE death elicited by Alu RNA accumulation caused by DICER1 gene mutation [52]. Elucidating whether these two inflammatory cascades play roles in the development of AMD-like features in aged Cxcr5^{-/-} mice will give insights into the roles of chemokine receptors in RPE death and AMD pathogenesis. Last, why were a large number of melanosomes and phagosomes present inside RPE in aged Cxcr5^{-/-} mice? Is this phenomenon only a consequence of or secondary effect to RPE death? Or is Cxcr5 necessary for phagocytotic clearance and recycling of the photoreceptor outer segment and autophagy by RPE cells? Answers to these questions are important for understanding the roles of Cxcl13-Cxcr5 signaling pathway in the pathogenesis of AMD.

Similar to Ccl2-Ccr2 and Cx3cl1-Cx3cr1 signaling pathways [25, 53], Cxcl13-Cxcr5 pathway regulates the migration of inflammatory cells, such as macrophage and microglial cells. Cxcr5 gene deficiency in senescent mice led to increased sub-retinal retention of these cells (Fig 8). It is interesting that some of these immune cells were also positive for RPE marker RPE65. Although why these sub-retinal immune cells had RPE marker is to further be elucidated, there are two postulated reasons: 1) the subretinal immune cells were transformed from RPE, which migrated to the subretinal space; 2) they were infiltrated immune cells (e.g., macrophage) and phagocytized the damaged or dead RPE cells, leading to some subretinal immune cells with the enclosed RPE markers. It is important to note that the functional role of Cxcr5 may be distinct between aged eye and laser-induced CNV: protective in the former, but pro-angiogenic in the latter. In the laser-induced CNV, the Cxcr5-expressing immune and inflammatory cells infiltrated to the sub-retina and CNV (unpublished results). Some Cxcr5⁺ cells were positive for Iba1, CD11b, or CD45, indicating they were macrophage and microglia cells. However, others were negative for Iba1 or CD11b, suggesting that Cxcl13-Cxcr5 signaling axis may regulate the migration of other immune cells. It is possible that the Cxcr5⁺CD45⁺Iba1⁻CD11b⁻ cells were lymphocytes because Cxcr5 is known to regulate the trafficking of T-cells and B-cells. The functions of the infiltrated immune and inflammatory cells in the laser-induced CNV and aged eye may be disparate. In the laser-induced CNV model, these cells are likely pro-inflammatory and/or angiogenic, producing cytokines, chemokines, angiogenic and/or growth factors that are conducive to CNV. However, in aged eyes, they likely act as phagocytic cells and participate in the clearance of lipid, metabolic wastes, and other by-products from the RPE and photoreceptors. Cxcl13-Cxcr5 signaling axis may play a role in regulating the trafficking of these cells from/to the eye. Cxcr5 deficiency can impair their migrations, resulting in their sub-retinal accumulations. These accumulated inflammatory cells can initiate pathological cascades of AMD in several alternative ways: 1) elicit innate immune responses, such as CMPF- α and interleukin-1 β ; and 3) increase inflammatory cell debris, lipid deposition and oxidative stress.

In conclusion, our findings suggest that Cxcr5 itself may protect RPE and retinal cells from degeneration during aging and, therefore, its loss may be implicated in age-related pathologies, such as AMD. The mechanisms include increased inflammation, such as the accumulation of immune and inflammatory cells to the sub-retinal space and increased TNF- α expression. Further elucidation of the mechanisms can not only provide insights into AMD etiology, but help to design new therapeutic treatments for the disease.

Supporting information

S1 Fig. The specificity of Anti-Cxc5 antibody. (A) Western blots (WB) detected a protein band of approximately 46 kDa (the predicated molecular weight for Cxcr5 is 42 kDa). The total proteins were prepared from the retinas of C57BL/6 wild type mice at ages of 2 mo (lanes 1–3), 15 mo (lanes 4–6), and 22 mo (lanes 7 and 8). (**B and C**) Immunofluorescence staining images with the retinal sections of 15-month-old C57BL/6 wild type (**B**) and Cxcr5^{-/-} (**C**) mice. GCL: ganglion cell layer; IPL: Inner plexiform layer; INL: inner nuclear layer; OPL: outer plexiform layer; 50 μm. (TIF)

S2 Fig. Glial cells express Cxcr5 in aged mouse retina. The 22-month-old C57BL/6 wild type mice were used for all the immunofluorescence staining. **(A-C)** Double labeling of Cxcr5 (green) and Lectin (red). **(D-F)** Double labeling of Cxcr5 (green) and CD11b (red). **(G-I)** Double labeling of Cxcr5 (green) and GFAP (red). GCL: ganglion cell layer; IPL: Inner plexiform layer; INL: inner nuclear layer; OPL: outer plexiform layer; ONL: outer nuclear layer. Scale bar: 50 μm.

(TIF)

S3 Fig. Retinal Müller cells express Cxcl13. (A) Immunofluorescence staining of anti-Cxcl13 with adult (2 months) C57BL/6 wild type mouse retina. **(B)** Immunofluorescence staining of anti-Cxcl13 with aged (15 months) Cxcr5^{-/-} mouse retina. **(C-E)** Double immunofluorescence staining of anti-Cxcl13 **(C)** and anti-glutamine synthetase (GS) **(D)** with aged (15 months) C57BL/6 wild type mouse retina. The merged image **(E)** shows the co-localization of Cxcl13 and GS at GCL and IPL. GCL: ganglion cell layer; IPL: Inner plexiform layer; INL: inner nuclear layer; OPL: outer plexiform layer; ONL: outer nuclear layer. Scale bar: 50 μm. (TIF)

S4 Fig. Spontaneous neovascularization (NV)-like lesion in aged (17 months old) Cxcr5^{-/-} **mice. (A)** H&E stained sections. Arrow indicated the NV-like lesion in the subretinal space.

(**B**) Immunofluorescence staining image of anti-Collagen IV (Col IV). The NV-like lesion in subretinal space was immunopositive for Col IV. (**C**) The merged picture of lectin staining image and the differential interference contrast (DIC) one. The NV-like lesion had a subretinal localization. (**D-F**) Double immunofluoresence staining sample image of anti-CD31 and anti-CD45. DAPI (blue) acted as couterstain. GCL: ganglion cell layer; IPL: inner plexiform layer; INL: inner nuclear layer; OPL: outer plexiform layer; ONL: outer nuclear layer; PS: photoreceptor segment; RPE: retinal pigment epithelium; Cho: choroid. Scale bar: 50µm. (TIF)

Acknowledgments

We sincerely thank Dr. Rhonda Grebe for assistance with TEM, Dr. Sean Hackett for providing the genomic DNA for the controls of rd8 PCR genotyping, and Drs. Long Zhao, Junsong Gong, and Tomohiro Masuda for the help with ERG instrument. We also sincerely thank Drs. James Handa and Debashis Sinha for the critical discussions about the study and Dr. Gerard A. Lutty for reading and editing the manuscript. This work was supported by Brightfocus Foundation (H.H.), Wilmer Pooled Professor Funds (H.H.), and an unrestricted gift from RBP (Wilmer).

Author Contributions

Conceptualization: HH.

Data curation: HH.

Formal analysis: HH YL LW WL.

Funding acquisition: HH.

Investigation: HH YL LW WL.

Methodology: HH.

Project administration: HH.

Resources: HH.

Supervision: HH.

Validation: HH YL LW WL.

Visualization: HH YL LW.

Writing – original draft: HH.

Writing - review & editing: HH YL LW.

References

- Yannuzzi LA, Negrao S, lida T, Carvalho C, Rodriguez-Coleman H, Slakter J, et al. Retinal angiomatous proliferation in age-related macular degeneration. 2001. Retina. 2012; 32 Suppl 1:416–34. Epub 2012/ 03/28.
- Brown DM, Kaiser PK, Michels M, Soubrane G, Heier JS, Kim RY, et al. Ranibizumab versus verteporfin for neovascular age-related macular degeneration. The New England journal of medicine. 2006; 355 (14):1432–44. Epub 2006/10/06. doi: 10.1056/NEJMoa062655 PMID: 17021319
- Rosenfeld PJ, Brown DM, Heier JS, Boyer DS, Kaiser PK, Chung CY, et al. Ranibizumab for neovascular age-related macular degeneration. The New England journal of medicine. 2006; 355(14):1419–31. Epub 2006/10/06. doi: 10.1056/NEJMoa054481 PMID: 17021318

- Gass JD. Drusen and disciform macular detachment and degeneration. Transactions of the American Ophthalmological Society. 1972; 70:409–36. Epub 1972/01/01. PubMed Central PMCID: PMC1310465. PMID: 4663679
- Green WR, Key SN 3rd. Senile macular degeneration: a histopathologic study. Transactions of the American Ophthalmological Society. 1977; 75:180–254. Epub 1977/01/01. PubMed Central PMCID: PMC1311549. PMID: 613523
- Klein R, Cruickshanks KJ, Nash SD, Krantz EM, Nieto FJ, Huang GH, et al. The prevalence of agerelated macular degeneration and associated risk factors. Archives of ophthalmology. 2010; 128 (6):750–8. Epub 2010/06/16. PubMed Central PMCID: PMC2896217. doi: <u>10.1001/archophthalmol.</u> 2010.92 PMID: 20547953
- Klein RJ, Zeiss C, Chew EY, Tsai JY, Sackler RS, Haynes C, et al. Complement factor H polymorphism in age-related macular degeneration. Science. 2005; 308(5720):385–9. Epub 2005/03/12. PubMed Central PMCID: PMC1512523. doi: 10.1126/science.1109557 PMID: 15761122
- Edwards AO, Ritter R 3rd, Abel KJ, Manning A, Panhuysen C, Farrer LA. Complement factor H polymorphism and age-related macular degeneration. Science. 2005; 308(5720):421–4. Epub 2005/03/12. doi: 10.1126/science.1110189 PMID: 15761121
- Haines JL, Hauser MA, Schmidt S, Scott WK, Olson LM, Gallins P, et al. Complement factor H variant increases the risk of age-related macular degeneration. Science. 2005; 308(5720):419–21. Epub 2005/ 03/12. doi: 10.1126/science.1110359 PMID: 15761120
- Maugeri A, Klevering BJ, Rohrschneider K, Blankenagel A, Brunner HG, Deutman AF, et al. Mutations in the ABCA4 (ABCR) gene are the major cause of autosomal recessive cone-rod dystrophy. American journal of human genetics. 2000; 67(4):960–6. Epub 2000/08/26. PubMed Central PMCID: PMC1287897. doi: 10.1086/303079 PMID: 10958761
- McKay GJ, Patterson CC, Chakravarthy U, Dasari S, Klaver CC, Vingerling JR, et al. Evidence of association of APOE with age-related macular degeneration: a pooled analysis of 15 studies. Human mutation. 2011; 32(12):1407–16. Epub 2011/09/02. PubMed Central PMCID: PMC3217135. doi: <u>10.1002/humu.21577</u> PMID: 21882290
- Anand A, Sharma NK, Gupta A, Prabhakar S, Sharma SK, Singh R. Superoxide dismutase1 levels in North Indian population with age-related macular degeneration. Oxidative medicine and cellular longevity. 2013; 2013:365046. Epub 2013/12/24. PubMed Central PMCID: PMC3864086. doi: 10.1155/2013/ 365046 PMID: 24363822
- Tuo J, Smith BC, Bojanowski CM, Meleth AD, Gery I, Csaky KG, et al. The involvement of sequence variation and expression of CX3CR1 in the pathogenesis of age-related macular degeneration. FASEB journal: official publication of the Federation of American Societies for Experimental Biology. 2004; 18 (11):1297–9. Epub 2004/06/23. PubMed Central PMCID: PMC1971128.
- Ding X, Patel M, Chan CC. Molecular pathology of age-related macular degeneration. Progress in retinal and eye research. 2009; 28(1):1–18. Epub 2008/11/26. PubMed Central PMCID: PMC2715284. doi: 10.1016/j.preteyeres.2008.10.001 PMID: 19026761
- Ambati J, Atkinson JP, Gelfand BD. Immunology of age-related macular degeneration. Nature reviews Immunology. 2013; 13(6):438–51. Epub 2013/05/25. PubMed Central PMCID: PMC3941009. doi: <u>10.</u> 1038/nri3459 PMID: 23702979
- Rattner A, Nathans J. Macular degeneration: recent advances and therapeutic opportunities. Nature reviews Neuroscience. 2006; 7(11):860–72. Epub 2006/10/13. doi: 10.1038/nrn2007 PMID: 17033682
- Bhutto I, Lutty G. Understanding age-related macular degeneration (AMD): relationships between the photoreceptor/retinal pigment epithelium/Bruch's membrane/choriocapillaris complex. Molecular aspects of medicine. 2012; 33(4):295–317. Epub 2012/05/01. PubMed Central PMCID: PMC3392421. doi: 10.1016/j.mam.2012.04.005 PMID: 22542780
- Hollyfield JG, Bonilha VL, Rayborn ME, Yang X, Shadrach KG, Lu L, et al. Oxidative damage-induced inflammation initiates age-related macular degeneration. Nature medicine. 2008; 14(2):194–8. Epub 2008/01/29. PubMed Central PMCID: PMC2748836. doi: 10.1038/nm1709 PMID: 18223656
- Kanda A, Abecasis G, Swaroop A. Inflammation in the pathogenesis of age-related macular degeneration. The British journal of ophthalmology. 2008; 92(4):448–50. Epub 2008/03/29. doi: 10.1136/bjo. 2007.131581 PMID: 18369057
- Ambati J, Anand A, Fernandez S, Sakurai E, Lynn BC, Kuziel WA, et al. An animal model of age-related macular degeneration in senescent Ccl-2- or Ccr-2-deficient mice. Nature medicine. 2003; 9(11):1390– 7. Epub 2003/10/21. doi: 10.1038/nm950 PMID: 14566334
- Takeda A, Baffi JZ, Kleinman ME, Cho WG, Nozaki M, Yamada K, et al. CCR3 is a target for age-related macular degeneration diagnosis and therapy. Nature. 2009; 460(7252):225–30. Epub 2009/06/16. PubMed Central PMCID: PMC2712122. doi: 10.1038/nature08151 PMID: 19525930

- Combadiere C, Feumi C, Raoul W, Keller N, Rodero M, Pezard A, et al. CX3CR1-dependent subretinal microglia cell accumulation is associated with cardinal features of age-related macular degeneration. The Journal of clinical investigation. 2007; 117(10):2920–8. Epub 2007/10/03. PubMed Central PMCID: PMC1994614. doi: 10.1172/JCI31692 PMID: 17909628
- Tuo J, Bojanowski CM, Zhou M, Shen D, Ross RJ, Rosenberg KI, et al. Murine ccl2/cx3cr1 deficiency results in retinal lesions mimicking human age-related macular degeneration. Invest Ophthalmol Vis Sci. 2007; 48(8):3827–36. Epub 2007/07/27.: 10.1167/iovs.07-0051. PubMed Central PMCID: PMC2048751. doi: 10.1167/iovs.07-0051 PMID: 17652758
- Li Y, Huang D, Xia X, Wang Z, Luo L, Wen R. CCR3 and choroidal neovascularization. PloS one. 2011; 6(2):e17106. Epub 2011/03/02. PubMed Central PMCID: PMC3039674. doi: 10.1371/journal.pone. 0017106 PMID: 21358803
- 25. Luhmann UF, Robbie S, Munro PM, Barker SE, Duran Y, Luong V, et al. The drusenlike phenotype in aging Ccl2-knockout mice is caused by an accelerated accumulation of swollen autofluorescent subretinal macrophages. Invest Ophthalmol Vis Sci. 2009; 50(12):5934–43. Epub 2009/07/07. PubMed Central PMCID: PMC2801148. doi: 10.1167/iovs.09-3462 PMID: 19578022
- Chinnery HR, McLenachan S, Humphries T, Kezic JM, Chen X, Ruitenberg MJ, et al. Accumulation of murine subretinal macrophages: effects of age, pigmentation and CX3CR1. Neurobiology of aging. 2012; 33(8):1769–76. Epub 2011/05/17. doi: 10.1016/j.neurobiolaging.2011.03.010 PMID: 21570740
- Vessey KA, Greferath U, Jobling AI, Phipps JA, Ho T, Waugh M, et al. Ccl2/Cx3cr1 knockout mice have inner retinal dysfunction but are not an accelerated model of AMD. Invest Ophthalmol Vis Sci. 2012; 53 (12):7833–46. Epub 2012/10/18. doi: 10.1167/iovs.12-10650 PMID: 23074204
- Mattapallil MJ, Wawrousek EF, Chan CC, Zhao H, Roychoudhury J, Ferguson TA, et al. The Rd8 mutation of the Crb1 gene is present in vendor lines of C57BL/6N mice and embryonic stem cells, and confounds ocular induced mutant phenotypes. Invest Ophthalmol Vis Sci. 2012; 53(6):2921–7. Epub 2012/ 03/27. PubMed Central PMCID: PMC3376073. doi: 10.1167/iovs.12-9662 PMID: 22447858
- Luhmann UF, Carvalho LS, Robbie SJ, Cowing JA, Duran Y, Munro PM, et al. Ccl2, Cx3cr1 and Ccl2/ Cx3cr1 chemokine deficiencies are not sufficient to cause age-related retinal degeneration. Experimental eye research. 2013; 107:80–7. Epub 2012/12/13. PubMed Central PMCID: PMC3562441. doi: 10. 1016/j.exer.2012.11.015 PMID: 23232206
- 30. Balkwill FR. The chemokine system and cancer. The Journal of pathology. 2012; 226(2):148–57. Epub 2011/10/13. doi: 10.1002/path.3029 PMID: 21989643
- Forster R, Mattis AE, Kremmer E, Wolf E, Brem G, Lipp M. A putative chemokine receptor, BLR1, directs B cell migration to defined lymphoid organs and specific anatomic compartments of the spleen. Cell. 1996; 87(6):1037–47. Epub 1996/12/13. PMID: 8978608
- 32. Krumbholz M, Theil D, Cepok S, Hemmer B, Kivisakk P, Ransohoff RM, et al. Chemokines in multiple sclerosis: CXCL12 and CXCL13 up-regulation is differentially linked to CNS immune cell recruitment. Brain: a journal of neurology. 2006; 129(Pt 1):200–11. Epub 2005/11/11.: 10.1093/brain/awh680.
- Howard OM, Dong HF, Su SB, Caspi RR, Chen X, Plotz P, et al. Autoantigens signal through chemokine receptors: uveitis antigens induce CXCR3- and CXCR5-expressing lymphocytes and immature dendritic cells to migrate. Blood. 2005; 105(11):4207–14. Epub 2005/02/17. PubMed Central PMCID: PMC1895027. doi: 10.1182/blood-2004-07-2697 PMID: 15713799
- Flynn G, Maru S, Loughlin J, Romero IA, Male D. Regulation of chemokine receptor expression in human microglia and astrocytes. Journal of neuroimmunology. 2003; 136(1–2):84–93. Epub 2003/03/ 07. PMID: 12620646
- Kanno M, Suzuki S, Tanaka J. Chemokines and Chemokine Receptors in Microglia. Microarray Analysis of Chemokines and Chemokine Receptors Gene Expression in Microglia. 2007. In: Neuroimmunology Research Focus [Internet]. Nova Science Publishers, Inc; [193–208].
- 36. Saeki H, Wu MT, Olasz E, Hwang ST. A migratory population of skin-derived dendritic cells expresses CXCR5, responds to B lymphocyte chemoattractant in vitro, and co-localizes to B cell zones in lymph nodes in vivo. European journal of immunology. 2000; 30(10):2808–14. Epub 2000/11/09. doi: 10.1002/ 1521-4141(200010)30:10<2808::AID-IMMU2808>3.0.CO;2-K PMID: 11069061
- Kizil C, Dudczig S, Kyritsis N, Machate A, Blaesche J, Kroehne V, et al. The chemokine receptor cxcr5 regulates the regenerative neurogenesis response in the adult zebrafish brain. Neural development. 2012; 7:27. Epub 2012/07/25. PubMed Central PMCID: PMC3441421. doi: 10.1186/1749-8104-7-27 PMID: 22824261
- Chan CC, Shen D, Hackett JJ, Buggage RR, Tuaillon N. Expression of chemokine receptors, CXCR4 and CXCR5, and chemokines, BLC and SDF-1, in the eyes of patients with primary intraocular lymphoma. Ophthalmology. 2003; 110(2):421–6. Epub 2003/02/13. doi: 10.1016/S0161-6420(02)01737-2 PMID: 12578791

- Weiss N, Deboux C, Chaverot N, Miller F, Baron-Van Evercooren A, Couraud PO, et al. IL8 and CXCL13 are potent chemokines for the recruitment of human neural precursor cells across brain endothelial cells. Journal of neuroimmunology. 2010; 223(1–2):131–4. Epub 2010/04/20. doi: 10.1016/j. jneuroim.2010.03.009 PMID: 20400187
- 40. Chang B, Hurd R, Wang J, Nishina P. Survey of common eye diseases in laboratory mouse strains. Invest Ophthalmol Vis Sci. 2013; 54(7):4974–81. Epub 2013/06/27. PubMed Central PMCID: PMC3723375. doi: 10.1167/iovs.13-12289 PMID: 23800770
- Wang L, Cano M, Handa JT. p62 provides dual cytoprotection against oxidative stress in the retinal pigment epithelium. Biochimica et biophysica acta. 2014; 1843(7):1248–58. Epub 2014/03/29. PubMed Central PMCID: PMC4019388. doi: 10.1016/j.bbamcr.2014.03.016 PMID: 24667411
- 42. Verbeke G, Molenberghs G. Linear Mixed Models for Longitudinal Data: New York: Springer-Verlag, Inc; 2000.
- Huang H, Parlier R, Shen JK, Lutty GA, Vinores SA. VEGF Receptor Blockade Markedly Reduces Retinal Microglia/Macrophage Infiltration into Laser-Induced CNV. PloS one. 2013; 8(8):e71808. Epub 2013/08/27. PubMed Central PMCID: PMC3748119. doi: 10.1371/journal.pone.0071808 PMID: 23977149
- 44. Huang H, Parlier R, Shen J, Lutty G, Vinores VA. Signaling Molecules Regulating Microglia/macrophage Recruitment To CNV. Invest Ophthalmol Vis Sci 53:ARVO E-Abstract 1666. 2012.
- **45.** Ma W, Zhao L, Fariss RN, Wong WT. Age-related Changes in Microglial Signaling in the Aging Retina: Potential Role of CXCL13. Invest Ophthalmol Vis Sci 55:ARVO E-Abstract 2262 2014.
- 46. Zanzottera EC, Messinger JD, Ach T, Smith RT, Freund KB, Curcio CA. The Project MACULA Retinal Pigment Epithelium Grading System for Histology and Optical Coherence Tomography in Age-Related Macular Degeneration. Invest Ophthalmol Vis Sci. 2015; 56(5):3253–68. Epub 2015/03/31. PubMed Central PMCID: PMC4455313. doi: 10.1167/iovs.15-16431 PMID: 25813989
- **47.** Pauleikhoff D, Harper CA, Marshall J, Bird AC. Aging changes in Bruch's membrane. A histochemical and morphologic study. Ophthalmology. 1990; 97(2):171–8. Epub 1990/02/01. PMID: <u>1691475</u>
- Huang H, Gandhi JK, Zhong X, Wei Y, Gong J, Duh EJ, et al. TNFalpha is required for late BRB breakdown in diabetic retinopathy, and its inhibition prevents leukostasis and protects vessels and neurons from apoptosis. Investigative ophthalmology & visual science. 2011; 52(3):1336–44. Epub 2011/01/08. PubMed Central PMCID: PMC3101693.
- 49. Murakami Y, Matsumoto H, Roh M, Giani A, Kataoka K, Morizane Y, et al. Programmed necrosis, not apoptosis, is a key mediator of cell loss and DAMP-mediated inflammation in dsRNA-induced retinal degeneration. Cell death and differentiation. 2014; 21(2):270–7. Epub 2013/08/21. PubMed Central PMCID: PMC3890945. doi: 10.1038/cdd.2013.109 PMID: 23954861
- 50. Crabb JW, Miyagi M, Gu X, Shadrach K, West KA, Sakaguchi H, et al. Drusen proteome analysis: an approach to the etiology of age-related macular degeneration. Proceedings of the National Academy of Sciences of the United States of America. 2002; 99(23):14682–7. Epub 2002/10/23. PubMed Central PMCID: PMC137479. doi: 10.1073/pnas.222551899 PMID: 12391305
- Hanus J, Zhang H, Wang Z, Liu Q, Zhou Q, Wang S. Induction of necrotic cell death by oxidative stress in retinal pigment epithelial cells. Cell death & disease. 2013; 4:e965. Epub 2013/12/18. PubMed Central PMCID: PMC3877549.
- Tarallo V, Hirano Y, Gelfand BD, Dridi S, Kerur N, Kim Y, et al. DICER1 loss and Alu RNA induce agerelated macular degeneration via the NLRP3 inflammasome and MyD88. Cell. 2012; 149(4):847–59. Epub 2012/05/01. PubMed Central PMCID: PMC3351582. doi: 10.1016/j.cell.2012.03.036 PMID: 22541070
- Raoul W, Feumi C, Keller N, Lavalette S, Houssier M, Behar-Cohen F, et al. Lipid-bloated subretinal microglial cells are at the origin of drusen appearance in CX3CR1-deficient mice. Ophthalmic research. 2008; 40(3–4):115–9. Epub 2008/04/19. PubMed Central PMCID: PMC2791110. doi: 10.1159/ 000119860 PMID: 18421223