High Resolution Spectral Domain Optical Coherence Tomography (SD-OCT) in Multiple Sclerosis: The First Follow Up Study over Two Years

Nermin Serbecic^{1,9}, Fahmy Aboul-Enein^{2*,9}, Sven C. Beutelspacher³, Clemens Vass¹, Wolfgang Kristoferitsch², Hans Lassmann⁴, Andreas Reitner¹, Ursula Schmidt-Erfurth¹

1 Department of Ophthalmology, Medical University of Vienna, Vienna, Austria, 2 Department of Neurology, SMZ-Ost Donauspital, Vienna, Austria, 3 Department of Ophthalmology, Faculty of Medicine Mannheim, University of Heidelberg, Mannheim, Germany, 4 Brain Research Centre, Medical University of Vienna, Austria

Abstract

Background: "Non-invasive, faster and less expensive than MRI" and "the eye is a window to the brain" are recent slogans promoting optical coherence tomography (OCT) as a new surrogate marker in multiple sclerosis (MS). Indeed, OCT allows for the first time a non-invasive visualization of axons of the central nervous system (CNS). Reduction of retina nerve fibre layer (RNFL) thickness was suggested to correlate with disease activity and duration. However, several issues are unclear: Do a few million axons, which build up both optic nerves, really resemble billions of CNS neurons? Does global CNS damage really result in global RNFL reduction? And if so, does global RNFL reduction really exist in all MS patients, and follow a slowly but steadily ongoing pattern? How can these (hypothesized) subtle global RNFL changes be reliably measured and separated from the rather gross RNFL changes caused by optic neuritis? Before generally being accepted, this interpretation needs further critical and objective validation.

Methodology: We prospectively studied 37 MS patients with relapsing remitting (n = 27) and secondary progressive (n = 10) course on two occasions with a median interval of 22.4±0.5 months [range 19–27]. We used the high resolution spectral domain (SD-)OCT with the Spectralis 3.5 mm circle scan protocol with locked reference images and eye tracking mode. Patients with an attack of optic neuritis within 12 months prior to the onset of the study were excluded.

Principal Findings: Although the disease was highly active over the observation period in more than half of the included relapsing remitting MS patients (19 patients/32 relapses) and the initial RNFL pattern showed a broad range, from normal to markedly reduced thickness, no significant changes between baseline and follow-up examinations could be detected.

Conclusions: These results show that caution is required when using OCT for monitoring disease activity and global axonal injury in MS.

Citation: Serbecic N, Aboul-Enein F, Beutelspacher SC, Vass C, Kristoferitsch W, et al. (2011) High Resolution Spectral Domain Optical Coherence Tomography (SD-OCT) in Multiple Sclerosis: The First Follow Up Study over Two Years. PLoS ONE 6(5): e19843. doi:10.1371/journal.pone.0019843

Editor: Christoph Kleinschnitz, Julius-Maximilians-Universität Würzburg, Germany

Received March 7, 2011; Accepted April 14, 2011; Published May 17, 2011

Copyright: © 2011 Serbecic et al. This is an open-access article distributed under the terms of the Creative Commons Attribution License, which permits unrestricted use, distribution, and reproduction in any medium, provided the original author and source are credited.

Funding: This study was funded by the Medical Research Society Vienna, DC (www.mfg22.at). The funders had no role in study design, data collection and analysis, decision to publish, or preparation of the manuscript.

Competing Interests: The authors have declared that no competing interests exist.

* E-mail: fahmy.aboul-enein@telering.at

9 These authors contributed equally to this work.

Introduction

Multiple sclerosis (MS) is supposed to be a chronic inflammatory disease of the central nervous system (CNS) causing demyelination and axonal degeneration [1]. The cause of MS is still unknown. Underlying pathogenetic mechanisms are regarded to be complex and heterogeneous. Initially they may be triggered from outside of the CNS, but finally may become compartmentalized within the CNS [2–9]. In most patients the disease follows a relapsing-remitting (RRMS), and only rarely a progressive course right from the disease onset (PPMS, primary progressive MS). After an uncertain period of time, many RRMS patients change into secondary progressive MS). Each MS patient follows his own individual disease course [10].

Neither the frequency and severity of relapses nor the disability in the first years after disease onset nor the lesion load in magnetic resonance images (MRI) nor any other established parameter nor biomarkers allow a reliable predication of individual disease courses so far [11–17]. Merely axonal injury is generally accepted to be the major pathological correlate of permanent disability in MS [18]. Thus, a method to measure reliably CNS axonal injury, could serve for disease monitoring in MS [19–20].

With OCT the retina can easily be visualized, its thickness measured and monitored over time. Initial findings supported OCT as a non-invasive and useful method. Baseline characteristics of the retinal nerve fibre layer (RNFL) of MS patients were found to be heterogeneous and ranged from normal to markedly reduced thickness [21–22]. The reduction of the RNFL seemed to correlate

with the numbers of prior bouts of optic neuritis (ON), disease duration, and to the MS subtype - with most significant RNFL reduction in PPMS and SPMS (with and without ON) [23-24]. However, focal RNFL changes caused by ON are rather gross [25–27]. They must be clearly separated from any other global RNFL reduction, which is supposedly subtle, and may even lie under the detection limit of even advanced SD-OCT techniques [20,26–27]. Long term studies performed with high resolution SD-OCT and rather large patient cohorts must provide the RNFL changes traceable for each included MS patient, to allow the readers a detailed interpretation [10,28]. RNFL reduction rates per year, which are calculated by one (baseline) measurement only, can never replace carefully performed long term follow-up studies, or serve as 'scientific proof' for continuously ongoing RNFL reduction ('RNFL thinning') [10,27]. In contrast, it remains yet completely unclear whether global RNFL reduction occurs continuously ('RNFL thinning') or stepwise, by accumulation of focal lesions, or both. Information about 'RNFL reduction rates per year' or 'RNFL thinning' should therefore be used with caution as they might be misleading. But whatever global RNFL reduction may be caused by, the most important issue is whether global RNFL reduction exists in all MS patients, or not and if so, whether subtle global RNFL changes can also be measured in short observation periods from 6 months to 2 years [23–24]. It is undisputed that advanced high resolution SD-OCT technique is a prerequisite [19,20,24,26-29].

For this purpose we studied a large cohort of 27 RRMS and 10 SPMS patients with a new advanced SD-OCT technique over a long observation period of approximately 22.4 ± 0.5 years. Moreover, despite partly intense disease activity with high relapse rates, none of the included patients had an ON within 12 months prior to onset of the study. In this study we analysed RNFL changes in relation to clinical data including age, gender, MS subtype, disease onset, disease duration, numbers of ON and relapses (prior to study entry, and during the observation period) as well as the treatment of each participant.

Methods

Participants

The study was approved by the local Ethics Committee (Commission of Medical Ethics of Vienna; Ethic Approval/ Registration Number: EK-08-028-0308 and Ethical commission of the Medical University of Vienna; Ethic Approval/Registration Number: 414/2008). Informed written consent was obtained from all patients and volunteers before study entry.

We described the RNFL baseline characteristics of 59 MS (42 RRMS, 17 SPMS) patients in detail previously [22]. All 59 MS patients were invited to participate in our study. Thirty-seven MS (27 RRMS, 10 SPMS) patients consented to, whereas 22 patients had withdrawn from further participation. One of these patients had an embolic stroke of the left anterior cerebral artery, and one deteriorated rapidly (EDSS 8.0). The remaining 20 patients declared that they were not willing for further study participation (showing no other causes). However, they remained clinically stable (data not shown).

We studied the 37 MS patients (27 RRMS, 10 SPMS) on two occasions with a median interval of 22.4±0.5 months [range 19 to 27 months] prospectively. The patients were consecutively recruited. MS diagnosis was based on clinical course, MRI and on cerebrospinal fluid (CSF) analysis [30]. Other differential diagnoses were consequently ruled out [31–34]. Oligoclonal bands were found in the CSF samples of all MS-patients. Patients with other diseases that reduce RNFL thickness such as glaucoma,

anterior ischemic optic neuropathy, high myopia, and congenital abnormalities of the optic nerves were excluded.

Baseline clinical neurological examinations, visual evoked potentials (VEP), and ophthalmologic examinations were performed within 7 days. No included patient had an ON within 12 months prior to the onset of the study. A summary of detailed demographic and clinical data for each included MS patient is given in table 1.

High Resolution spectral domain OCT

The RNFL measurement was described in detail previously [22,25-26]. Briefly, we used a high resolution SD-OCT which combines OCT technology with a confocal scanning laser ophthalmoscope (Heidelberg Engineering, Heidelberg, Germany, Spectralis software version 4.0.3.0, Eye Explorer Software 1.6.1.0). A special eye tracking mode (TrueTracTM) and high scanning speed allows the reduction of artefacts due to eye movement. Each peripapillary OCT is registered and locked to a reference image. OCT software can identify previous scan locations and "guide" the OCT laser beam to scan the same location again. To optimize the signal to noise ratio and image quality 16 frames (B scans) of the same scanning position were averaged with the Automatic Real-Time averaging mode (ART mode). All RNFL scans were acquired in the high-resolution acquisition mode allowing a more detailed differentiation of retinal layers, with pupil dilation. All RNFL scans were performed several times by one skilled and trained observer (N.S.) within one session until at least 3 highquality scans were achieved and used for further analysis. The observer had no knowledge of any clinical data or the specific baseline data.

Visual function testing, Visual Field Analysis, Visual evoked potentials (VEP)

Visual function testing, Visual Field Analysis and Visual evoked potentials were described in detail previously [22,25].

Statistics

The statistics used was described in detail previously [22].

Results

The results of our study performed with the high resolution SD-OCT can be summarized briefly as follows. Over a median observation period of 22.4 ± 0.5 months (range from 19 to 27 months) the RNFL measurements of each MS patient were unchanged compared to baseline (figure 1). The minimal changes ($\pm 2 \mu m$) in some follow up scans were within the intersession variation (figure 1 and 2) [26,27,29]. Mean globally RNFL values were found highest in RRMS patients without ON. Mean RNFL were found lower in RRMS with ON and in SPMS with and without ON. However, in all 4 groups the individual RNFL values ranged from normal to markedly reduced, globally or at least in one of the six peripapillary sectors (figure 1) [22].

The visual and contrast acuity and sensitivity tests (ETDRS, Sloan and Pelli-Robson-charts), the colour vision test (Lanthony D-15) and the Humphrey visual field analysis and the visual evoked potentials showed also no changes compared to the baseline [22]. Again, neither age nor disease duration nor MS subtype was found correlated to RNFL changes.

Discussion

In the past few years many OCT studies of MS patients, metaanalyses and reviews aroused great interest [19,20–24]. OCT was

No	MS subtype	sex	age at onset	before 1 st OCT examination					follow-up		
				therapy	relapses [*]	ON		age at	age at	relapses*	therapy
						right	left	baseline	follow-up		
	RRMS	f	34.5	MITOX, GLAT, IFN(b), IFN(a)	7	0	0	40.5	42.25	3	natalizumab
2	RRMS	f	18.5	IFN(a), IFN(b)	4	0	0	23.5	25.25	3	natalizumab
3	RRMS	f	36.0	MITOX ¹ , IFN(a)	7	0	0	42.0	43.5	2	natalizumab
4	RRMS	f	31.5	none	3	0	0	38.0	40.25	0	none
5	RRMS	m	40.0	IFN(a)	3	0	0	45.5	47.5	0	IFN(a) ² ; none
6	RRMS	f	28.5	IFN(b)	3	0	0	39.0	40.75	2	IFN(b), natalizumab ³
7	RRMS	f	43.0	GLAT, IFN(b), none ⁴	4	0	0	48.0	49.75	3	none, natalizumab
8	RRMS	f	40.0	none	2	0	0	42.25	44.0	0	none
9	RRMS	m	24.0	none	2	0	0	25.0	26.5	0	none
10	RRMS	f	18.0	GLAT, none⁵	2	0	0	19.75	21.5	1	none
11	RRMS	f	29.75	IFN(a) ⁶ , none	4	0	0	36.0	37.5	1	none
12	RRMS	m	31.0	IFN(b)	2	0	0	33.25	35.0	1	IFN(b)
13	RRMS	m	51.0	IFN(b)	2	0	0	52.0	54.75	0	IFN(b)
14	RRMS	f	23.75	none	2	0	0	27.0	28.5	0	none ⁷
15	RRMS	m	27.5	GLAT	4	0	0	39.0	40.75	0	GLAT
16	RRMS	f	30.0	IFN(b) ⁸ , none	4	0	0	46.0	48.5	0	none
17	RRMS	m	39.0	IFN(c)	4	0	0	45.0	47.25	1	IFN(c)
18	RRMS	f	20.0	IFN(a) ⁹ , none	2	0	0	23.0	25.25	2	none
19	RRMS	f	16.0	GLAT	4	0	0	61.0	63.25	0	GLAT
20	RRMS	f	20.5	IFN(b) ¹⁰ , none	5	0	0	28.0	30.25	1	none
21	RRMS	f	26.0	IFN(a), IFN(b), MITOX ¹¹ , none	9	1	1	32.0	34.0	0	none
22	RRMS	f	17.75	IFN(a), IFN(b)	6	1	3	19.75	21.75	1	IFN(b) ¹² , natalizumak
23	RRMS	f	31.0	IFN(a), IFN(b)	4	1	0	36.0	38.25	0	IFN(b)
24	RRMS	f	20.0	IFN(b)	8	1	1	47.5	49.0	1	IFN(b)
25	RRMS	m	22.5	GLAT, IFN(a), IFN(b), natalizumab	10	0	1	42.5	44.0	0	natalizumab
26	RRMS	f	20.0	IFN(a)	3	0	4	41.0	42.5	0	IFN(a)
27	RRMS	m	31.0	GLAT ¹³ , none	2	0	1	33.0	35.25	0	none
28	SPMS	m	40.0	GLAT, MITOX ¹⁴ , none	3	0	0	46.5	48.5	0	none
29	SPMS	f	13.0	IFN(b), MITOX ¹⁵ , none	5	0	0	27.0	29.25	2	none
30	SPMS	f	38.0	GLAT, none	3	0	0	45.0	47.25	0	none
31	SPMS	f	33.5	none	3	0	0	56.0	58.25	0	none
32	SPMS	m	28.0	IFN(a), IFN(b)	11	0	0	47.25	49.0	1	IFN(b)
33	SPMS	m	25.0	IFN(c), GLAT, IFN(a), IFN(b)	10	1	1	47.5	49.75	1	IFN(b)
34	SPMS	m	22.0	IFN(b)	5	1	0	30.5	32.25	2	IFN(b) ¹⁶ , none
35	SPMS	f	16.0	IFN(a), MITOX ¹⁷ , none	6	0	2	44.25	46.5	2	none
36	SPMS	f	50.0	GLAT	4	0	2	53.5	55.75	2	GLAT
37	SPMS		29.0	IFN(b)	3	0	1	52.0	53.75	0	IFN(b)

Table 1. Summary of demographic and clinical data.

ON, optic neuritis;

*, relapses treated with high dose steroid pulse therapy; no included patient had an ON within 12 months prior to the beginning of the study; GLAT, glatiramer-acetate 20 mg subcutaneous once daily; MITOX, mitoxantrone; IFN(a), interferon beta 1a intramuscularly once per week; IFN(b), interferon beta 1a (44 μg) subcutaneous trice per week; IFN(c), interferon beta 1b (250 µg) subcutaneous alternate day;

¹, discontinued (48 mg mitoxantrone per m² body surface); **none**, neither specific immunomodulatory or immunsuppressive therapy, drug holiday; ², drug withdrawal 9 months after 1st OCT examination;

, start 7 months before 2nd OCT examination;

drug withdrawal 12 months before 1st OCT examination;

, drug withdrawal 6 months before 1st OCT examination;

drug withdrawal 20 months before 1st OCT examination;

⁷, strict vegan diet caused vitamin B12 and folate deficiency;

⁸, high titres of anti-interferon autoantibodies, drug withdrawal 14 months before 1st OCT examination;

⁹, drug withdrawal 25 months before 1st OCT examination; ¹⁰, drug withdrawal 8 months before 1st OCT examination;

- ¹¹, mitoxantrone cumulative dose 96 mg per m² body surface, drug withdrawal 10 months before 1st OCT examination;
- ¹², change to natalizumab 2 months after 1st OCT examination;
- ¹³, drug withdrawal 6 months before 1st OCT examination;
- ¹⁴, mitoxantrone cumulative dose 92 mg per m² body surface, drug withdrawal 10 months before 1st OCT examination;
- ¹⁵, mitoxantrone cumulative dose 92 mg per m² body surface, drug withdrawal 26 months before 1st OCT examination;
- ¹⁶, drug withdrawal 5 months after 1st OCT examination.

¹⁷, mitoxantrone cumulative dose 108 mg per m² body surface, drug withdrawal 27 months before 1st OCT examination;

doi:10.1371/journal.pone.0019843.t001

suggested to be useful for monitoring the effects of neuroprotective therapies on MS disease course [19-20]. However, many core issues are still under intense discussion. Of most importance is that RNFL measurements performed under essentially the same conditions but by different OCT devices, differ significantly, and thus cannot be used or compared interchangeably [29]. The differences may be explained by the different technologies used (time domain vs. spectral domain), retinal segmentation algorithms, scanning speed, pupil dilation and other special technical features such as special eye tracking mode or high resolution acquisition modes or simply by intersession or inter-observer variability [29]. In contrast to rather gross 'focal' RNFL reduction rates about 5 µm to 40 µm, a global RNFL reduction about 2 µm to 4 µm per year ('RNFL thinning') was suggested in MS patients without ON [20,23]. But 'RNFL reduction rates per year' or 'RNFL thinning' are statistical definitions only, and at least completely invalid, when not determined carefully in long-term follow up studies. Firstly, it is well known that the range of RNFL thickness in healthy individuals is wide (mean, $97.2 \,\mu\text{m}\pm9.7$; range from 75 µm to 125 µm) and that RNFL thickness decreases with age [27]. Even when thousands of values for RNFL thickness would be averaged to a statistically highly significant and irrevocably mean, the initial RNFL thickness of the respective

individual MS patient is unknown. Hence, a simple mathematical correlation between only one (baseline) RNFL value and disease duration cannot replace follow-up RNFL measurements during long observation periods. Recently, a minimum observation period of at least 2 years was suggested to be required to detect any subtle global RNFL changes in MS patients without ON, if they exist at all [20].

Secondly, it is yet unknown whether global RNFL reduction (apart from RNFL changes due to ON) really exists in all MS patients, and if so, when RNFL reduction may occur and whether it arises from continuously ongoing or relapsing (remitting) axonal changes. The hypothesized global RNFL reduction may already occur years before MS onset, or in very early stages of the disease, but also in later stages of the disease. Progressive axonal changes may be elusive in short but obvious in long observations periods. Accordingly, someone might assume, however that the hypothesized continuous but subtle RNFL reduction should occur when the disease course changes from the relapsing-remitting to the secondary progressive phase, or follows a progressive course right from the beginning in some cases of progressive relapsingremitting MS. However, Henderson et al. reported that they did not detect any significant RNFL reduction ('RNFL thinning') in 34 MS patients with progressive disease (18 PPMS, 16 SPMS) in a

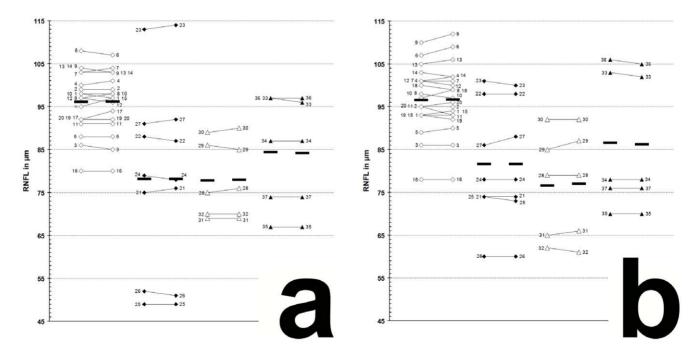

Figure 1. Global RNFL changes between baseline and follow-up examination. a, left eye; **b**, right eye; **1–37**, patient 1–37 (see table 1 for demographic and clinical data); **white squares**, RRMS without ON (baseline|–follow-up); **black squares**, RRMS with ON (baseline|–follow-up); **white triangles**, SPMS without ON (baseline|–follow-up); **black triangles**, SPMS with ON (baseline|–follow-up); **black bars**, means. doi:10.1371/journal.pone.0019843.g001

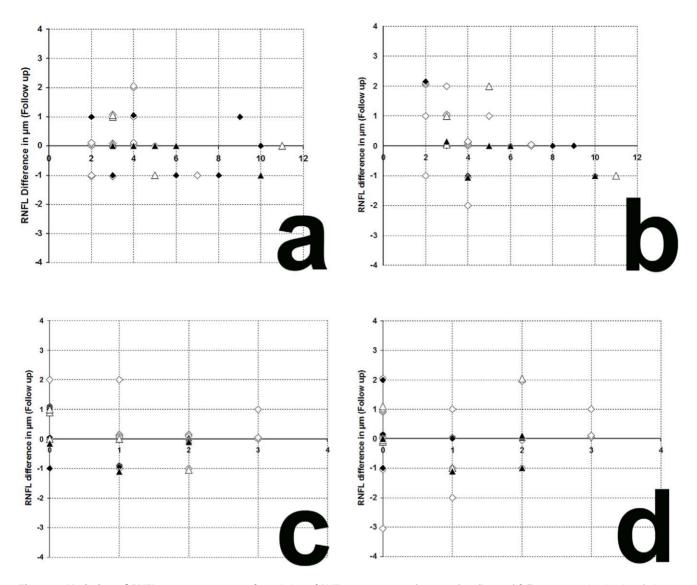

Figure 2. Variation of RNFL measurements. a, b: variation of RNFL measurements between baseline and follow-up examination in relation to the total relapses (without ON) before study entry. c, d: variation of RNFL measurements between baseline and follow-up examination in relation to the relapses (without ON) during the observation period. a, left eye; b, right eye; c, left eye; d, right eye; white squares, RRMS without ON; black squares, RRMS with ON; white triangles, SPMS without ON; black triangles, SPMS with ON. doi:10.1371/journal.pone.0019843.g002

rather long observation period (median 575 days, range from 411 to 895) [24]. From that it is conceivable that (hypothesized) global RNFL changes either do not exist, or that global RNFL changes are too subtle to be detected with conventional TD-OCT or that the observation period was too short. However, most clinical trials are frequently around 6 to 12 months. Anyway, the supposed RNFL reduction rates about 2 μ m per year are below the detection limits of time domain- and even most SD-OCT devices (variations up to 5 μ m) [26,29]. Thirdly, rather gross and focal RNFL changes can hardly be separated from any other hypothesized subtle, progressive RNFL reduction, and thus may interfere with any predication of subtle global RNFL changes.

Finally, whatever, the underlying pathogenetic mechanisms might be, it is completely unclear whether the damage of few axons along the optic nerves represent really the anatomic and functional fate of hundred of billions neurons in the entire CNS. In fact, only rarely the MRI lesion load correlates to the clinical course of MS patients. Consequently, the question arises why the RNFL thickness should indeed correlate strictly to MRI parameters and the clinical course of MS patients. In other words, why should an hypothesized retrograde trans-synaptic axonal degeneration have such an effect on the RNFL, but in contrast does an ON not lead to widespread <u>anterograde</u> axonal degeneration in the whole CNS? To the best of our knowledge ON was never found to be correlated to, or proclaimed to cause diffuse axonal degeneration in the whole CNS, respectively brain atrophy.

In conclusion, even if most of the MS patients follow a primary relapsing-remitting course with clinical stable intervals over months, years or sometimes even decades, that does of course not rule out subclinical 'silent' ongoing degenerative changes [35]. Whether such hypothesized changes really exist in all MS patients remain to be critically and objectively evaluated. As others we propose standardized technical requirements [24,27,29,34]. However, in our long term study performed with advanced SD-OCT technique we did not find RNFL reduction ('RNFL thinning') in a

well defined cohort of RRMS and SPMS with partly intense disease activity. Our data suggest that OCT can yet not replace MRI, or even serve as new surrogate marker in MS.

References

- 1. Compston A, Coles A (2008) Multiple sclerosis. Lancet 372: 1502–1517.
- 2. Goodin DS (2009) The causal cascade to multiple sclerosis: a model for MS pathogenesis. PLoS One 4: e4565.
- Haarmann A, Deiss A, Prochaska J, Foerch C, Weksler B, et al. (2010) Evaluation of soluble junctional adhesion molecule-A as a biomarker of human brain endothelial barrier breakdown. PLoS One 5: e13568.
- Kuenz B, Lutterotti A, Ehling R, Gneiss C, Haemmerle M, et al. (2008) Cerebrospinal fluid B cells correlate with early brain inflammation in multiple sclerosis. PLoS One 3: e2559.
- Brettschneider J, Tumani H, Kiechle U, Muche R, Richards G, et al. (2009) IgG antibodies against measles, rubella, and varicella zoster virus predict conversion to multiple sclerosis in clinically isolated syndrome. PLoS One 4: e7638.
- Brettschneider J, Czerwoniak A, Senel M, Fang L, Kassubek J, et al. (2010) The chemokine CXCL13 is a prognostic marker in clinically isolated syndrome (CIS). PLoS One 5: e11986.
- Stoop MP, Singh V, Dekker LJ, Titulaer MK, Stingl C, et al. (2010) Proteomics comparison of cerebrospinal fluid of relapsing remitting and primary progressive multiple sclerosis. PLoS One 5: e12442.
- Ban M, Elson J, Walton A, Turnbull D, Compston A, et al. (2008) Investigation of the role of mitochondrial DNA in multiple sclerosis susceptibility. PLoS One 3: e2891.
- Cox MB, Cairns MJ, Gandhi KS, Carroll AP, Moscovis S, et al. (2010) MicroRNAs miR-17 and miR-20a inhibit T cell activation genes and are underexpressed in MS whole blood. PLoS One 5: e12132.
- Gilmore CP, Cottrell DA, Scolding NJ, Wingerchuk DM, Weinshenker BG, et al. (2010) A window of opportunity for no treatment in early multiple sclerosis? Mult Scler 16: 756–759.
- Ge Y, Grossman RI, Udupa JK, Wei L, Mannon LJ, et al. (2000) Brain atrophy in relapsing-remitting multiple sclerosis and secondary progressive multiple sclerosis: longitudinal quantitative analysis. Radiology 214: 665–670.
- Kremenchutzky M, Rice GP, Baskerville J, Wingerchuk DM, Ebers GC (2006) The natural history of multiple sclerosis: a geographically based study 9: observations on the progressive phase of the disease. Brain 129: 584–594.
- Fisniku LK, Brex PA, Altmann DR, Miszkiel KA, Benton CE, et al. (2008) Disability and T2 MRI lesions: a 20-year follow-up of patients with relapse onset of multiple sclerosis. Brain 131: 808–817.
- Optic Neuritis Study Group (2008) Multiple sclerosis risk after optic neuritis: final optic neuritis treatment trial follow-up. Arch Neurol 65: 727–732.
- Mostert JP, Koch MW, Steen C, Heersema DJ, De Groot JC, et al. (2010) T2 lesions and rate of progression of disability in multiple sclerosis. Eur J Neurol 17: 1471–1475.
- Aboul-Enein F, Krssák M, Höftberger R, Prayer D, Kristoferitsch W (2010) Reduced NAA-levels in the NAWM of patients with MS is a feature of progression. A study with quantitative magnetic resonance spectroscopy at 3 Tesla. PLoS One 5: e11625.
- 17. Leray E, Yaouanq J, Le Page E, Coustans M, Laplaud D, et al. (2010) Evidence for a two-stage disability progression in multiple sclerosis. Brain 133: 1900–1913.
- Lassmann H, Brück W, Lucchinetti CF (2007) The immunopathology of multiple sclerosis: an overview. Brain Pathol 17: 210–218.
- Frohman EM, Fujimoto JG, Frohman TC, Calabresi PA, Cutter G, et al. (2008) Optical coherence tomography: a window into the mechanisms of multiple sclerosis. Nat Clin Pract Neurol 4: 664–675.

Author Contributions

Conceived and designed the experiments: NS FA-E. Performed the experiments: NS FA-E SCB. Analyzed the data: NS FA-E SCB CV WK HL AR US-E. Contributed reagents/materials/analysis tools: NS FA-E SCB WK CV US-E. Wrote the paper: NS FA-E WK HL.

- Petzold A, de Boer JF, Schippling S, Vermersch P, Kardon R, et al. (2010) Optical coherence tomography in multiple sclerosis: a systematic review and meta-analysis. Lancet Neurol 9: 921–932.
- Henderson AP, Trip SA, Schlottmann PG, Altmann DR, Garway-Heath DF, et al. (2008) An investigation of the retinal nerve fibre layer in progressive multiple sclerosis using optical coherence tomography. Brain 131: 277–287.
- Serbecic N, Aboul-Enein F, Beutelspacher SC, Graf M, Kircher K, et al. (2010) Heterogeneous pattern of retinal nerve fiber layer in multiple sclerosis. High resolution optical coherence tomography: potential and limitations. PLoS One 2010 5: e13877.
- Talman LS, Bisker ER, Sackel DJ, Long DA, Jr., Galetta KM, et al. (2010) Longitudinal study of vision and retinal nerve fiber layer thickness in multiple sclerosis. Ann Neurol 67: 749–760.
- Henderson AP, Trip SA, Schlottmann PG, Altmann DR, Garway-Heath DF, et al. (2010) A preliminary longitudinal study of the retinal nerve fiber layer in progressive multiple sclerosis. J Neurol 257: 1083–1091.
- Serbecic N, Beutelspacher SC, Kircher K, Reitner A, Schmidt-Erfurth U (2010) Interpretation of RNFLT values in multiple sclerosis-associated acute optic neuritis using high-resolution SD-OCT device. Acta Ophthalmol 2010: doi:10.1111/j.1755-3768.2010.02013.x.
- Serbecic N, Beutelspacher SC, Aboul-Enein FC, Kircher K, Reitner A, et al. (2010) Reproducibility of high-resolution optical coherence tomography measurements of the nerve fibre layer with the new Heidelberg Spectralis optical coherence tomography. Br J Ophthalmol 2010: doi:10.1136/ bjo.2010.186221.
- Khanifar AA, Parlitsis GJ, Ehrlich JR, Aaker GD, D'Amico DJ, et al. Retinal nerve fiber layer evaluation in multiple sclerosis with spectral domain optical coherence tomography. Clin Ophthalmol 2010; 4: 1007–13.
- Feigin V, Kurtzke JF, Korczyn A, Beghi E, Brown A (2009) Bridging the gap between experimental and non-experimental neuroepidemiology, and ultimately - between neuroepidemiological research and practice: round table discussion at the First International Congress on Clinical Neurology and Epidemiology. Neuroepidemiology 33: 296–304.
- Wolf-Schnurrbusch UE, Ceklic L, Brinkmann CK, Iliev ME, Frey M, et al. (2009) Macular thickness measurements in healthy eyes using six different optical coherence tomography instruments. Invest Ophthalmol Vis Sci 50: 3432–3437.
- Polman CH, Reingold SC, Edan G, Filippi M, Hartung HP, et al. (2005) Diagnostic criteria for multiple sclerosis: 2005 revisions to the "McDonald Criteria". Ann Neurol 58: 840–846.
- Mader S, Lutterotti A, Di Pauli F, Kuenz B, Schanda K, et al. (2010) Patterns of antibody binding to aquaporin-4 isoforms in neuromyelitis optica. PLoS One 5: e10455.
- Aboul-Enein F, Krssák M, Höftberger R, Prayer D, Kristoferitsch W (2010) Diffuse white matter damage is absent in neuromyelitis optica. AJNR Am J Neuroradiol 31: 76–79.
- Krampla W, Aboul-Enein F, Jecel J, Lang W, Fertl E, et al. (2009) Spinal cord lesions in patients with neuromyelitis optica: a retrospective long-term MRI follow-up study. Eur Radiol 19: 2535–2543.
- Bendschneider D, Tornow RP, Horn FK, Laemmer R, Roessler CW, et al. (2010) Retinal nerve fiber layer thickness in normals measured by spectral domain OCT. J Glaucoma 19: 475–482.
- Green AJ, McQuaid S, Hauser SL, Allen IV, Lyness R, et al. (2010) Ocular pathology in multiple sclerosis: retinal atrophy and inflammation irrespective of disease duration. Brain 133: 1591–1601.