Stecher, Chaffron, Käppeli et *al.* Figure S9
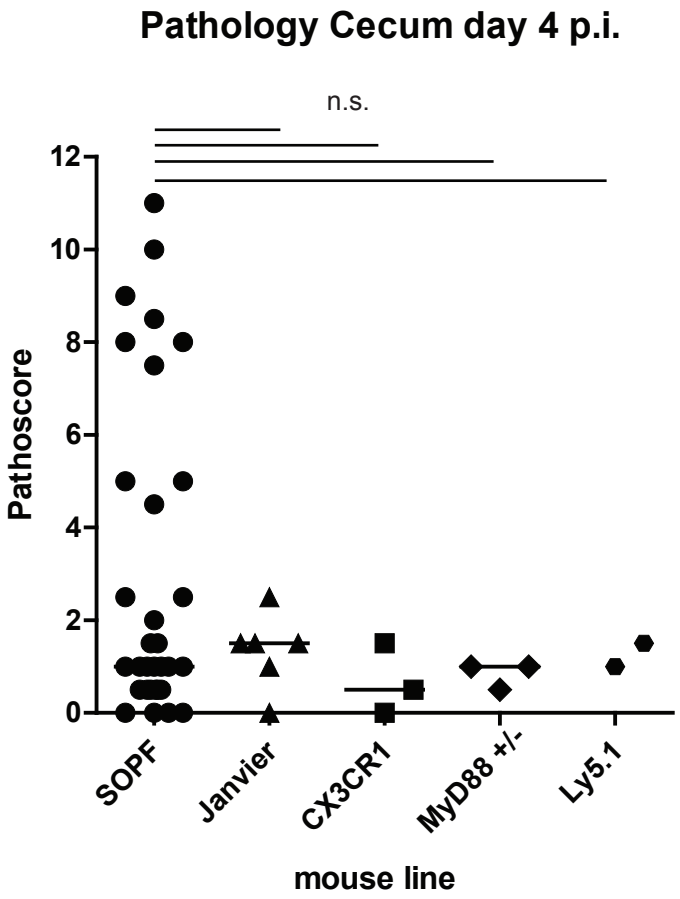
Development of Salmonella-induced gut inflammation in mice with differential fecal *E.coli* tires