Quantitative Determination of Regional Lesion Volume and Distribution in Children and Adults with Relapsing-Remitting Multiple Sclerosis

Rezwan Ghassemi^{1,9}, Sridar Narayanan^{1,9}, Brenda Banwell^{2,3}, John G. Sled², Manohar Shroff², Douglas L. Arnold^{1,*}, on behalf of the Canadian Pediatric Demyelinating Disease Network

1 Montreal Neurological Institute, McGill University, Montreal, Quebec, Canada, 2 The Hospital for Sick Children, University of Toronto, Toronto, Ontario, Canada, 3 The Children's Hospital of Philadelphia, Philadelphia, Pennsylvania, United States of America

Abstract

Introduction: Onset of MS occurs during childhood in about 5% of cases. It is unclear whether very young age at MS onset, when the nervous system is still myelinating, affects MS lesion accrual or regional distribution.

Objective: To compare the frequency, volume and distribution of T2 and T1 lesions in children and adults with relapsing-remitting multiple sclerosis (RRMS).

Methods: Lesions were segmented on T2- and T1-weighted MRI images from 29 children and 29 adults with RRMS, matched for disease duration.

Results: All subjects exhibited T2-weighted brain lesions. Children had higher whole-brain T2-weighted-lesion-volume (T2LV) compared to adults (mean (SD) in cm³: 12.76(2.7) vs. 10.03(3.4), p < 0.0013). The supratentorial-T2LV was similar in children and adults (8.45(1.7) vs. 7.94(1.7), mean (SD), p = 0.2582), but adults were more likely to have supratentorial lesions (96.5% vs. 68.9%, p < 0.012). Children were more likely to have infratentorial-T2-weighted lesions (75.9% vs. 43.4%, p < 0.03), specifically in the brainstem (62.1% vs. 26.7%, p < 0.019) and the pons (48.3% vs. 17.24%, p < 0.024), had higher infratentorial-T2-weighted-lesion counts (4.1(5.6) vs. 1.45(2.3), p < 0.021), a greater infratentorial-T2LV (4.31(2.7) vs. 2.08(2.4), p < 0.0013), and a greater infratentorial-T1-weighted-lesion-volume (T1LV) (3.7(2.5) vs. 1.08(1.9), p < 0.0007). Whole-brain-T1LV was higher in children (9.3(2.5) vs. 6.43(2.1), p > 0.001). Adult MS patients had higher supratentorial-T1-Weighted lesions (58.6% vs. 23.3%, p < 0.015).

Discussion: Onset of MS during childhood is associated with a higher volume of brain lesions in the first few years of disease relative to adults. Children with MS are more likely than adults to have T2 and T1 lesions in the infratentorial white matter, raising the possibility of preferential immune targeting of more mature myelin. Children with MS have a lower supratentorial T1 lesion burden, possibly reflecting more effective remyelination and repair in brain regions that are still engaged in active primary myelination.

Citation: Ghassemi R, Narayanan S, Banwell B, Sled JG, Shroff M, et al. (2014) Quantitative Determination of Regional Lesion Volume and Distribution in Children and Adults with Relapsing-Remitting Multiple Sclerosis. PLoS ONE 9(2): e85741. doi:10.1371/journal.pone.0085741

Editor: Christophe Lenglet, University of Minnesota, United States of America

Received July 29, 2013; Accepted November 30, 2013; Published February 26, 2014

Copyright: © 2014 Ghassemi et al. This is an open-access article distributed under the terms of the Creative Commons Attribution License, which permits unrestricted use, distribution, and reproduction in any medium, provided the original author and source are credited.

Funding: This study was funded by the Canadian Institutes of Health Research, the Multiple Sclerosis Society of Canada, and the Canadian Multiple Sclerosis Scientific Research Foundation. The funders had no role in study design, data collection and analysis, decision to publish, or preparation of the manuscript.

Competing Interests: Ms. Ghassemi, Dr. Sled, Dr. Shroff and Dr. Arnold have declared that no competing interests exist. Dr. Narayanan has received personal compensation for consulting activities from NeuroRx Research, Teva Innovation Canada, and Biogen Idec Canada. Dr. Banwell serves as an advisor, without financial compensation, for clinical trials in pediatric multiple sclerosis for Biogen-Idec, Novartis, Eli Lilly, and Sanofi-Aventis. This does not alter the authors' adherence to all the PLOS ONE policies on sharing data and materials.

* E-mail: douglas.arnold@mcgill.ca

• These authors contributed equally to this work.

Introduction

The onset of MS during childhood and adolescence occurs in the context of ongoing maturation of neural networks and during primary myelination. The very young age of pediatric MS patients also inherently limits the potential for a prolonged subclinical phase of the disease. MRI provides a window into the inflammatory aspects of MS, as illustrated by T2-weighted lesion analyses, and to the relative severity of tissue injury as demonstrated by T1-weighted focal lesions and changes in brain volume [1]. While the correlation of focal white matter lesions with clinical disability may be modest in clinical trials, where the range of disease is limited, over the entire spectrum of disease severity the correlation of total focal white matter lesion volume and clinical disability is relatively strong [2].

The onset of MS during childhood is being increasingly recognized. Pediatric MS is characterized by a relapsing-remitting disease course, and with a relatively low risk of early physical disability [3]. Recent studies have reported the key MRI features that characterize MS in children [4-6], and have supported the applicability of the 2010 McDonald diagnostic criteria for MS [7] in the pediatric population (with some specific considerations). More direct comparison of lesion distribution and volume between pediatric and adult-onset MS cohorts, however, are rare [5]. We previously evaluated lesion characteristics of children with a first attack of demyelination to the lesion distribution and volumes of an adult MS cohort [8]. In the present work, we evaluate lesion count, distribution and volume in pediatric and adult MS patients matched for disease duration (time since first attack) in order to explore whether the low risk of early disability in children relates to a lower lesion burden, and to evaluate whether lesion distribution in children is influenced by the potential for greater lesion repair in the context of active, primary, age-expected myelination. To this end, we used advanced image processing techniques to segment tissues in brain images, compute regional lesion load, and generate lesion frequency maps for children and adults with RRMS.

Materials and Methods

Demographics

For the adult patients written informed consent was obtained from all adult-onset MS patients. The consent form and study were approved by the Research Ethics Boards at the Montreal Neurological Institute and Hospital. For the pediatric patients written informed consent was obtained from the legal guardians of all pediatric-onset MS patients enrolled prior to age 18 years. Assent was obtained verbally and when possible, in writing, from all pediatric patients old enough to fully comprehend the assent document. The study was approved by the Research Ethics Boards at the Hospital for Sick Children.

Participants included 29 children with RRMS (mean age at time of scan (SD): 15.33 (2.1) yrs, age range: 10.08-17.82 yrs; 23 female and 6 male, mean age at time of first attack: 11.8 (3.64) yrs, age range: 4.7-16.8 yrs) (Table 1). Cognitive and neuroimaging features of some of these pediatric MS patients have been included in our prior work [9]. A comparison group of 29 adult patients with RRMS was selected retrospectively from a prior imaging study (mean age at time of scan (SD): 32.53 (6.9) yrs, range: 20.61-48.62; 21 female and 8 male, mean age at time of first attack: 29.4 (7.4) yrs, range: 18.4-46.44). Pediatric and adult-onset MS groups were matched for disease duration (defined as the time from first clinical demyelinating attack to the date of MRI) and sex. RRMS in the children was defined by the occurrence of two or more demyelinating attacks (separated by more than 30 days and involving multiple areas of the CNS, or by MRI evidence of new lesions over time [10]. The 2010 McDonald criteria were not validated for use in children at the time the present cohort was selected, and thus none of the children were diagnosed with MS on the basis solely of a first demyelinating attack and concurrent presence of MRI features meeting these 2010 criteria at onset [7]. Children with an initial attack meeting criteria for acute disseminated encephalomyelitis (ADEM) were required to have two or more non-ADEM attacks for MS diagnosis. RRMS in the adults was defined by Poser criteria [11].

MRI acquisition

Children with MS were scanned on a single 1.5T GE TwinSpeed Excite 12.0 scanner at the Hospital for Sick Children. The standardized MRI protocol included an axial dual-contrast PD-weighted/T2-weighted fast spin-echo sequence acquired parallel to the line connecting the inferior aspects of the genu and splenium of the corpus callosum (callosal line) (TR/TE1/TE2=3500/15/63 ms, 256×256 matrix, 1 signal average, 250 mm FOV, 2 mm thick contiguous slices, 90° flip angle), and a sagittal T1-weighted 3D spoiled gradient-recalled echo sequence (TR/TE=22/8 ms, 1 signal average, 250 mm FOV, 1.5 mm slice thickness, 30° flip angle).

MRI examinations of the adult MS group were performed using a 1.5T Philips Gyroscan ACS II (Philips Medical Systems, Best, The Netherlands) at the Montreal Neurological Institute. Proton density and T2-weighted images were obtained using an axial dual-contrast PD-weighted/T2-weighted fast spin-echo sequence (TR/TE1/TE2 = 2075/32/90, 256×256 matrix, 1 signal average, 250 mm FOV, 3 mm thick contiguous slices, 90° flip angle), followed by an axial T1-weighted 3D spoiled gradient-recalled echo sequence (TR/TE = 35/10 ms, 256×256 matrix, 1 signal average, 3 mm slice thickness, 40° flip angle). Both sequences were angulated parallel to the callosal line.

Data analysis

All images were evaluated for adequate signal-to-noise ratio, freedom from significant motion or other artifact, and consistency of the sequence parameters [12]. To account for differing slice thickness between images from children and adults, PD-, T2- and T1-weighted images from the children were resampled to match the sampling of the images from adults, i.e. with axial slices of 3 mm thickness and in-plane voxel dimensions of 0.98 mm×0.98 mm. A pre-processing routine was run on all images to correct for intensity non-uniformity [13], to remove skull and scalp, and to linearly register the PD- and T1-weighted images to the T2-weighted image in order to provide voxel-wise anatomical alignment across the modalities [14]. The intensity range was normalized within each image, using a two-piece linear transformation similar to the one described by Nyul et al. [15]

Lesion segmentation

Supratentorially, T2-weighted (T2w) lesion segmentation was performed in a semi-automated manner. An initial segmentation was performed using a locally-developed, automated, multispectral Bayesian technique [16], as previously described [8]. Using an interactive, mouse-driven visualization software package (DISPLAY, McConnell Brain Imaging Centre, MNI), the T2weighted lesion labels output by the initial segmentation were superimposed on the T1-, T2-, and PD-weighted images, carefully reviewed and, if necessary, manually corrected. Due to different MRI intensity characteristics between supra- and infratentorial lesions, infratentorial T2-weighted lesions were not reliably identified using the automated methods and were segmented manually.

T1-weighted (T1w) hypointense regions first were confirmed to be bright on T2-weighted images. T1 hypointensities then were segmented automatically by applying an intensity threshold relative to the mean intensity of surrounding normal-appearing white matter. As the pediatric and adult patients were scanned using slightly different protocols, the contrast of the T1-weighted sequences differed between the two groups. To minimize any potential bias in the T1-weighted lesion borders that could occur as a consequence of protocol differences, we used existing images from a separate group of 10 adult MS patients scanned using both the pediatric and adult protocols (on the MNI Philips scanner) to determine the intensity thresholds that yielded equivalent T1weighted lesion volumes on the same individuals for both protocols. Based on these results, a T1-weighted intensity Table 1. Demographic data in the pediatric and adult groups.

Data	Pediatric MS	Adult MS
Number of patients (N)	29	29
Sex (F/M, % female)	23/6 (76.6% female)	21/8 (72.4% female)
Age at time of first attack, years Mean (SD)	11.8 (3.64)	29.4 (7.4)
Age at time of first attack, years (Range)	4.7–16.8	18.4-46.44
Disease duration, years Mean (SD)	4.2 (2.6)	4 (2.9)
Disease duration, years (Range)	0.15–10.36	0.24-9.54
Age at time of scan, years Mean (SD)	15.33 (2.1)	32.53 (6.9)
Age at time of scan, years (Range)	10.08–17.82	20.61-48.62

The pediatric and adult MS groups were matched for disease duration (t-test, p = 0.78) and proportion of females (Fisher's exact test, p = 0.76). doi:10.1371/journal.pone.0085741.t001

threshold of 85% of the mean intensity of surrounding white matter for the pediatric protocol was determined to be equivalent to a threshold of 83% for the adult protocol.

To enable spatial analyses over multiple subjects and to correct for differences in head size, the T2-weighted and T1-weighted images and lesion labels for each subject were transformed into stereotaxic space based on a non-linear automated multiscale feature-matching algorithm [17].

For each patient group (pediatric and adult), two lesion frequency masks were calculated in stereotaxic space for T2weighted lesions; one for the supratentorial region, and one for the infratentorial region. An average T2-weighted anatomical image also was created for each group.

The total number of T2w and T1w lesions, and the total number of lesions in the supra- and infratentorial compartments, were calculated for each patient in native space. The minimum size criterion for counting a T2-weighted lesion was 3 voxels (9 mm³). Clusters of lesion voxels were considered as distinct lesions only if they were separated by at least one voxel.

The proportion of pediatric and adult RRMS patients with lesions in the supra- and infratentorial space, and then more specifically in the cerebellum and the brainstem as a whole, as well as for the midbrain, pons and medulla oblongata, were assessed for each group. The cerebellar peduncles were considered to be part of the brainstem.

Statistical analysis

T2- and T1-weighted lesion volumes were calculated separately for the supratentorial and infratentorial regions in each group. Because of skew in the distribution of lesion volumes, a logarithmic transformation (log (variable+constant)) was applied to better approximate a normal distribution and allow the use of parametric statistical tests [18]. Continuous non-normalized variables were analyzed using the non-parametric Mann-Whitney U-test. Student's t-tests were used to assess whether normalized lesion volumes differed significantly between the pediatric and adult groups.

Fisher's exact test was used to assess whether significant differences existed between the pediatric MS and adult MS groups in terms of the incidence of T2 and T1-weighted lesions in the supratentorial and infratentorial regions.

For patients exhibiting infratentorial T2-weighted lesions, Fisher's exact test also was applied to test for significant differences between the two groups in the proportion of T2-weighted lesions located within the brainstem and each subregion (midbrain, pons and medulla oblongata). After defining a periventricular regional mask, as previously described [19], lesion volumes in the non-periventricular versus periventricular brain regions were compared between the pediatric and adult MS groups using the Mann-Whitney U test.

T2-weighted lesion counts were performed separately for the supratentorial and infratentorial regions and the entire brain in each group. T-tests were used to assess whether lesion counts were significantly different between pediatric and adult MS groups.

Given that our comparisons were pre-specified, guided by prior studies, we considered a p-value of 0.05 as the threshold for significance.

Results

Children and adults with MS had similar total brain T2-weighted lesion counts (35.9 (40.8) vs. 28.8 (22.01), p = 0.41), but the total T2-weighted lesion volume in the whole brain was higher in the children compared to the adults; (12.76 (2.7) cm³ vs. 10.03 (3.4) cm³, p < 0.0013).

Evaluating supra- and infratentorial regions separately revealed regional differences. In the supratentorial region, the number (31.8 (38.44) vs. 27.3 (20.91), p>0.58) and volume $(8.45 (1.7) \text{ cm}^3 \text{ vs.})$ 7.94 (1.7) cm³, mean (SD), p>0.26) of T2w lesions were comparable between children and adults with RRMS (Table 2). In the infratentorial region, children with MS had a higher incidence of T2-weighted lesions than adults (N: 22 (75.9%) vs. 13 (43.4%), p<0.031), specifically in the brainstem as a whole (18) (62.1%) vs. 8 (26.7%), p<0.019) and the pons in particular (14 (48.3%) vs. 5 (17.2%), p<0.024) (Figure 1 and Table 2). Lesions were infrequent in the midbrain or medulla in both children and adults, which precluded comparison of lesion distribution in these regions. When evaluating the infratentorial regions as a whole, the number of infratentorial T2-weighted lesions was significantly higher in children with RRMS compared to adults (4.1 (5.6) vs. 1.45 (2.3), p < 0.021), and children exhibited greater infratentorial T2-weighted lesion volume (4.31 (2.7) cm³ vs. 2.08 (2.4) cm³, p<0.0013).

We specifically measured the volume of lesions within the periventricular region mask, given that periventricular lesions are an important component of current diagnostic criteria for MS [20]. Periventricular T2-weighted lesion volumes were nearly identical between the pediatric and adult MS groups (7.5 (2.2) vs. 7.1 (2.7), p>0.9124).

Whole-brain T1-weighted lesion volume was higher in children compared to adults (9.3 (2.5) cm^3 vs. 6.43 (2.1) cm^3 , p<0.001). However, regionally, adult MS patients were more likely to exhibit supratentorial T1-weighted lesions (28 (96.5%) vs. 20 (68.9%),

Table 2. Supratentorial and infratentorial incidence and volume of T2 and T1-weighted lesions.

Variable	Statistic	Pediatric MS	Adult MS	P value
Number of patients	Ν	29	29	-
Number of patients exhibiting supratentorial T2w lesions	N (%)	29 (100%)	29 (100%)	p = 1.000 ¹
Number of patients exhibiting supratentorial T1w lesions	N (%)	20 (68.9%)	28 (96.5%)	p<0.012 ¹
Number of patients exhibiting infratentorial T2w lesions	N (%)	22 (75.9%)	13 (43.4%)	p<0.031 ¹
Number of patients exhibiting infratentorial T1w lesions	N (%)	17 (58.6%)	7 (23.3%)	p<0.015 ¹
Number of patients exhibiting brainstem T2w lesions	N (%)	18 (62.1%)	8 (26.7%)	p<0.019 ¹
Number of patients exhibiting pontine T2w lesions	N (%)	14 (48.3%)	5 (17.24%)	p<0.024 ¹
Total T2w lesion volume in entire brain, cm ³	Mean (SD)	12.6 (2.7)	10.03 (3.4)	p<0.001 ²
Total T1w lesion volume in entire brain, cm ³	Mean (SD)	9.3 (2.5)	6.43 (2.1)	p<0.001 ²
T2w supratentorial lesion volume, cm ³	Mean (SD)	8.45 (1.7)	7.94 (1.7)	$p = 0.26^{2}$
T1w supratentorial lesion volume, cm ³	Mean (SD)	5.5 (0.92)	6.41 (2.1)	p<0.037 ²
T2w infratentorial lesion volume, cm ³	Mean (SD)	4.3 (2.7)	2.08 (2.4)	p<0.0013 ³
T1w infratentorial lesion volume, cm ³	Mean (SD)	3.7 (2.5)	1.08 (1.9)	p<0.0007 ³
Ratio of T1:T2-weighted supratentorial lesion volumes	Mean (SD)	0.67 (0.15)	0.80 (0.2)	p<0.007
Ratio of T1:T2-weighted infratentorial lesion volumes	Mean (SD)	0.81 (0.53)	0.52 (0.7)	p=0.081
T2w periventricular lesion volume, cm ³	Mean (SD)	7.5 (2.2)	7.1 (2.7)	$p = 0.9124^2$
T2w non-periventricular lesion volume, cm ³	Mean (SD)	7.7 (1.8)	6.6 (1.95)	$p = 0.067^2$
T2w supratentorial lesion counts	Mean (SD)	31.8 (38.44)	27.3 (20.91)	$p = 0.58^2$
T2w infratentorial lesion counts	Mean (SD)	4.1 (5.6)	1.45 (2.3)	p<0.021 ²
Total T2w lesion count in entire brain	Mean (SD)	35.9 (40.8)	28.8 (22.01)	$p = 0.41^2$

¹measured using Fisher's exact test; ²measured using two-tailed t-test, ³measured using non-parametric Wilcoxon test. doi:10.1371/journal.pone.0085741.t002

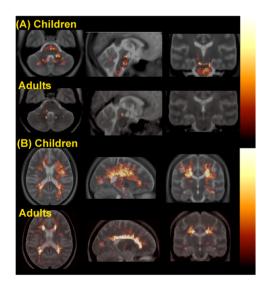

Figure 1. Lesion frequency maps (axial (left), sagittal (middle) and coronal (right) views) in the hot metal color scale showing the infratentorial (A) and supratentorial (B) T2-weighted lesion distributions in children with RRMS (rows 1 and 3) vs. adults with RRMS (rows 2 and 4), superimposed on the average T2-weighted structural images (in grey scale) for each group. The intensity of each voxel in the overlay represents the group frequency for lesions at each location. doi:10.1371/journal.pone.0085741.g001

p<0.01), had greater supratentorial T1-weighted lesion volumes (5.5 (0.92) cm³ vs. 6.41 (2.1) cm³, mean (SD), p<0.037), and showed higher supratentorial ratios of T1w:T2w lesion volumes (0.80 (0.2) vs. 0.67 (0.15), p<0.007). Relative to adults, the pediatric MS patients exhibited a greater frequency of infratentorial T1-weighted lesions (17 (58.6%) vs. 7 (23.3%), p<0.015), and a greater infratentorial T1-weighted lesion volume (3.77 (2.5) cm³ vs. 1.08 (1.9) cm³, p<0.0007). The infratentorial ratio of T1w:T2w lesion volume was not different between the pediatric and adult MS groups (0.81 (0.53) vs. 0.52 (0.7), p>0.08).

Discussion

We compared T2 and T1-weighted lesion volume, counts and lesion distribution between children and adults with RRMS matched for disease duration. Despite their young age, children with MS accrued greater overall volumes of T2 and T1-weighted lesion than adult RRMS patients. Regional analyses revealed that the infratentorial region was more affected in children than in adults with MS.

Our findings are in agreement with those of Yeh et al. [5] who reported comparable overall T2w lesion volume between children and adults and a trend towards higher T1w lesion volume in children with RRMS [5]. Regional lesion volumes were not assessed in that report.

Given the time course of normal primary brain myelination, we deliberately sought to compare the more developmentally mature white matter of the brainstem and cerebellum with the actively myelinating supratentorial white matter [21–23]. We showed that pediatric RRMS patients were more likely than adult-onset MS

patients to have infratentorial lesions, potentially implicating a preferential targeting of more mature white matter in children.

A tendency for large T2 lesions has been reported in pediatric MS [24,25], and thus we were concerned that the higher T2w lesion volume in the pediatric MS patients might reflect larger lesions, rather than a greater number of discrete lesions. However, total lesion counts did not differ between the pediatric and adultonset MS groups. The mean lesion count in the current pediatric MS cohort (35.9), is very similar to the total lesion count (43.56) obtained as part of our prior pediatric MS studies, in which we utilized a manual lesion identification technique in a group of children with average age of 11 years [26] - suggesting that the pediatric patients included in the present study do not have unusually high lesion volumes. A higher total T2w lesion count in pediatric compared to adult-onset MS patients was reported by Waubant et al [27]. However, the fact that their two populations were not matched for disease duration limits comparison to our study.

Children with established RRMS had a greater likelihood of having infratentorial T2w lesions relative to adults, particularly in the brainstem, and more specifically in the pons. This is in line with our earlier observation in a different group of children that the presence of brainstem lesions, rather than the broader categorization of "infratentorial", lesions is more characteristic for MS in children [26].

In addition to higher total T1w lesion volume in pediatric-onset MS, the accrual of tissue injury differed by brain region. In the supratentorial region, a smaller fraction of T2–hyperintense lesion was T1-hypointense in the children with MS than in the adults, whereas in the infratentorial region, the T1:T2 lesion volume ratio was similar. This finding raises the intriguing possibility that active primary myelination, as would be expected in the supratentorial regions during childhood and adolescence, might serve to more effectively remyelinate lesions in this region, limiting T1w lesion formation.

Although the MRI protocol used for the adult MS patients was not identical to the protocol in place for the pediatric MS study,

References

- van Wacsberghe JH, Kamphorst W, De Groot CJ, van Walderveen MA, Castelijns JA, et al. (1999) Axonal loss in multiple sclerosis lesions: magnetic resonance imaging insights into substrates of disability. Ann Neurol 46: 747–754.
- Caramanos Z, Francis SJ, Narayanan S, Lapierre Y, Arnold DL (2012) Large, nonplateauing relationship between clinical disability and cerebral white matter lesion load in patients with multiple sclerosis. Arch Neurol 69: 89–95.
- Banwell B, Bar-Or A, Giovannoni G, Dale RC, Tardieu M (2011) Therapies for multiple sclerosis: considerations in the pediatric patient. Nat Rev Neurol 7: 109–122.
- Verhey LH, Branson HM, Shroff MM, Callen DJ, Sled JG, et al. (2011) MRI parameters for prediction of multiple sclerosis diagnosis in children with acute CNS demyelination: a prospective national cohort study. Lancet Neurol 10: 1065–1073.
- Yeh EA, Weinstock-Guttman B, Ramanathan M, Ramasamy DP, Willis L, et al. (2009) Magnetic resonance imaging characteristics of children and adults with paediatric-onset multiple sclerosis. Brain 132: 3392–3400.
- Ketelslegers IA, Neuroboom RF, Boon M, Catsman-Berrevoets CE, Hintzen RQ (2010) A comparison of MRI criteria for diagnosing pediatric ADEM and MS. Neurology 74: 1412–1415.
- Polman CH, Reingold SC, Banwell B, Clanet M, Cohen JA, et al. (2011) Diagnostic criteria for multiple sclerosis: 2010 revisions to the McDonald criteria. Ann Neurol 69: 292–302.
- Ghassemi R, Antel SB, Narayanan S, Francis SJ, Bar-Or A, et al. (2008) Lesion distribution in children with clinically isolated syndromes. Ann Neurol 63: 401– 405.
- Till C, Ghassemi R, Aubert-Broche B, Kerbrat A, Collins DL, et al. (2011) MRI correlates of cognitive impairment in childhood-onset multiple sclerosis. Neuropsychology 25: 319–332.
- Krupp LB, Banwell B, Tenembaum S (2007) Consensus definitions proposed for pediatric multiple sclerosis and related disorders. Neurology 68: S7–12.

this should not have had a significant influence on our T2-weighted lesion measurements, since the contrast between grey matter, white matter and lesions was similar across groups (contrast ratios in white matter vs. grey matter in the children vs. the adults was 1.36 (0.08) vs. 1.38 (0.12) (p>0.7)). In addition, to avoid a bias in lesion volume estimates due to the thinner slices of the images acquired in the children, we resampled these images to match the 3 mm axial slice thickness of the adult scans. As described, we also performed specific analyses and made minor adjustments to lesion thresholds to control for the small contrast differences in the T1w images obtained with the pediatric and adult MRI protocols.

Current and emerging new MS therapies are known to reduce new white matter lesion formation [28–32]. Our findings, and those of Yeh et al. [5] confirm that pediatric-onset MS is associated with a MRI burden of disease at least as great as is seen in adults with MS - providing compelling rationale to ensure prompt treatment of pediatric MS patients. The presence of T1weighted lesions in children, and particularly the greater frequency of such lesions, relative to adults, in the highly eloquent regions of the brainstem, raises concern regarding irreversible focal injury and the potential for future disability.

Acknowledgments

We would like to thank Melissa McGowan, Sandra Magalhaes, Ruth Weiss and Garry Detzler, the study coordinators. We also wish to thank all the children and their families who generously contributed their time to this research.

Author Contributions

Conceived and designed the experiments: RG SN BB JGS MS DA. Performed the experiments: RG. Analyzed the data: RG. Contributed reagents/materials/analysis tools: BB DA. Wrote the paper: RG BB SN DA.

- Poser CM, Paty DW, Scheinberg L, McDonald WI, Floyd AD, et al. (1983) New diagnostic criteria for multiple sclerosis: Guidelines for research protocols. Annals of Neurology 13: 227–231.
- Gedamu EL, Collins DL, Arnold DL (2008) Automated quality control of brain MR images. J Magn Reson Imaging 28: 308–319.
- Sled JG, Zijdenbos AP, Evans AC (1998) A nonparametric method for automatic correction of intensity nonuniformity in MRI data. IEEE Trans Med Imaging 17: 87–97.
- Collins DL, Neelin P, Peters TM, Evans AC (1994) Automatic 3D intersubject registration of MR volumetric data in standardized Talairach space. J Comput Assis Tomogr 18: 192–205.
- Nyul LG, Udupa JK (1999) On standardizing the MR image intensity scale. Magn Reson Med 42: 1072–1081.
- Francis SJ (2004) Automatic lesion identification in MRI of multiple sclerosis patients. M. Sc. Thesis, McGill University, Montreal, Canada.
- Collins DL, Evans AC (1997) ANIMAL: Validation and Applications of Non-Linear Registration-Based Segmentation. International Journal of Pattern Recognition and Artificial Intelligence 11: 1271–1294.
- Afifi AA, Kotlerman JB, Ettner SL, Cowan M (2007) Methods for improving regression analysis for skewed continuous or counted responses. Annu Rev Public Health 28: 95–111.
- Narayanan S, Fu L, Pioro E, De Stefano N, Collins DL, et al. (1997) Imaging of axonal damage in multiple sclerosis: spatial distribution of magnetic resonance imaging lesions. Ann Neurol 41: 385–391.
- Polman CH, Reingold SC, Edan G, Filippi M, Hartung HP, et al. (2005) Diagnostic criteria for multiple sclerosis: 2005 revisions to the "McDonald Criteria". Ann Neurol 58: 840–846.
- Steen RG, Ogg RJ, Reddick WE, Kingsley PB (1997) Age-related changes in the pediatric brain: quantitative MR evidence of maturational changes during adolescence. AJNR Am J Neuroradiol 18: 819–828.

- Lenroot RK, Giedd JN (2006) Brain development in children and adolescents: insights from anatomical magnetic resonance imaging. Neurosci Biobehav Rev 30: 718–729.
- Paus T, Collins DL, Evans AC, Leonard G, Pike B, et al. (2001) Maturation of white matter in the human brain: a review of magnetic resonance studies. Brain Res Bull 54: 255–266.
- 24. Gallucci M, Caulo M, Cerone G, Masciocchi C (2001) Acquired inflammatory white matter disease. Childs Nerv Syst 17: 202–210.
- Laribiere A, Miremont-Salame G, Reyre H, Abouelfath A, Liege L, et al. (2005) Surveillance of adverse effects during a vaccination campaign against meningitis C. European journal of clinical pharmacology 61: 907–911.
- Callen DJ, Shroff MM, Branson HM, Lotze T, Li DK, et al. (2009) MRI in the diagnosis of pediatric multiple sclerosis. Neurology 72: 961–967.
- Waubant E, Chabas D, Okuda DT, Glenn O, Mowry E, et al. (2009) Difference in disease burden and activity in pediatric patients on brain magnetic resonance imaging at time of multiple sclerosis onset vs adults. Arch Neurol 66: 967–971.

- Bar-Or A, Calabresi PA, Arnold D, Markowitz C, Shafer S, et al. (2008) Rituximab in relapsing-remitting multiple sclerosis: a 72-week, open-label, phase I trial. Ann Neurol 63: 395–400.
- Rose JW, Watt HE, White AT, Carlson NG (2004) Treatment of multiple sclerosis with an anti-interleukin-2 receptor monoclonal antibody. Ann Neurol 56: 864–867.
- O'Connor P, Comi G, Montalban X, Antel J, Radue EW, et al. (2009) Oral fingolimod (FTY720) in multiple sclerosis: two-year results of a phase II extension study. Neurology 72: 73–79.
- Comi G, Filippi M, Wolinsky JS (2001) European/Canadian multicenter, double-blind, randomized, placebo-controlled study of the effects of glatiramer acetate on magnetic resonance imaging-measured disease activity and burden in patients with relapsing multiple sclerosis. European/Canadian Glatiramer Acetate Study Group. Ann Neurol 49: 290–297.
- Barkhof F, Polman CH, Radue EW, Kappos L, Freedman MS, et al. (2007) Magnetic resonance imaging effects of interferon beta-1b in the BENEFIT study: integrated 2-year results. Arch Neurol 64: 1292–1298.