Intestinal Parasites in First World War German Soldiers from "Kilianstollen", Carspach, France



Matthieu Le Bailly¹*, Michaël Landolt², Leslie Mauchamp¹, Benjamin Dufour¹

1 University of Franche-Comte, CNRS UMR 6249 Chrono-Environment, Besancon, France, 2 PAIR, CNRS UMR 7044 Archimède, ZA Sud, CIRSUD, Sélestat, France

Abstract

Paleoparasitological investigations revealed the presence of intestinal helminths in samples taken from the abdominal cavities of two German soldiers, recovered in the First World War site named "Kilianstollen" in Carspach, France. Eggs from roundworm, whipworm, tapeworm and capillariids were identified. The morphological and morphometrical comparison, followed by statistical analyses, showed that the Carspach capillariid eggs are similar to rodent parasites. Poor sanitary conditions in the trenches, the lack of knowledge of parasites, and the widespread presence of commensal animals, can explain the occurrence of such parasites in human intestines. This study is the second dealing with 20th century human samples. It confirms the presence of intestinal worms in First World War German soldiers. In this case study, the application of statistics to precise measurements facilitated the diagnosis of ancient helminth eggs and completed the microscopic approach.

Citation: Le Bailly M, Landolt M, Mauchamp L, Dufour B (2014) Intestinal Parasites in First World War German Soldiers from "Kilianstollen", Carspach, France. PLoS ONE 9(10): e109543. doi:10.1371/journal.pone.0109543

Editor: Érika Martins Braga, Universidade Federal de Minas Gerais, Brazil

Received July 19, 2014; Accepted September 5, 2014; Published October 15, 2014

Copyright: © 2014 Le Bailly et al. This is an open-access article distributed under the terms of the Creative Commons Attribution License, which permits unrestricted use, distribution, and reproduction in any medium, provided the original author and source are credited.

Data Availability: The authors confirm that all data underlying the findings are fully available without restriction. All relevant data are within the paper and its Supporting Information files.

Funding: These authors have no support or funding to report.

Competing Interests: The authors have declared that no competing interests exist.

* Email: matthieu.lebailly@univ-fcomte.fr

Introduction

Paleoparasitology has developed over the past century and is recognized as a branch of parasitology specialized in studying ancient parasites recovered from paleontological and archaeological sites [1,2]. As this research field develops, it increasingly uses modern tools to recover and identify parasites, thereby pushing back the frontiers of the discipline in terms of time scale and possibilities. Although different parasite residues can be recovered in archaeological samples, i.e., macro-remains, dissemination forms or biomolecules, intestinal helminth eggs have been the most widely studied markers since the early stages of paleoparasitology. However the diagnosis of parasite eggs under microscopy remains difficult as egg characteristics (morphology and morphometry) do not often lead to a specific diagnosis, but also because these characteristics disappear over time as a result of taphonomy. In the 1980s, researchers interested in the study of ancient parasites began applying statistical approaches to attempt to differentiate ancient eggs. This was the case for whipworm eggs (Trichuris sp.), one of the most prevalent parasites in archaeological sites [3,4]. More recently, paleoparasitologists used statistical approaches in order to identify capillariid eggs recovered in various contexts in Argentina, and confirmed the efficiency of such a tool for paleoparasitological diagnoses [5,6,7]. Here, we present the results of an original study carried out on modern samples, dated to the First World War, using statistics to complete the classical paleoparasitological analyses and to improve the diagnosis of intestinal parasite eggs.

Materials and Methods

Site presentation

The "Kilianstollen" was a German gallery built during the winter of 1915/1916 [8]. It was directly connected to the second trench of the first German battle line localized in Carspach (west of the city of Altkirch) in the Alsace region, France. The gallery was around 125 meters long, situated between 3.5 and 6 meters below the surface and was used as a refuge during enemy attacks. On March 18th 1918, heavy French shelling on the "Kilianstollen" position forced part of the German company (94th Infantry Company reserve) to seek refuge in the gallery. At around 1.30 pm, the southern part of the gallery (the shallower part) collapsed on 34 soldiers. Among them, 21 could not be saved and were left in the gallery [9]. During the excavations carried out at "Kilianstollen" in 2011, the bodies of the 21 soldiers were recovered. Sediment samples were collected from the abdominal cavity of three soldiers recovered during the excavations (Figure 1) [10,11]. The pluridisciplinary study, involving archaeologists, anthropologists, and historians, led to the exact identification of the soldiers. Samples in our study came from a 22 years old corporal (sample #1012); a 20 years old soldier (sample #1018); and a 35 years old sergeant (sample # 1019).

Ethic statements

Excavations of the "Kilianstollen" ($47^{\circ}37'51.9''$ N and $7^{\circ}13'04.4''E$) were performed by the PAIR under the direction of M. Landolt. Excavation authorization was granted by the Regional Service of Archaeology of Alsace, France (Order numbers 2007/227 and 2011/047). Three sediment samples (#1012, #1018 and #1019) were



Figure 1. The soldiers recovered during the excavations of "Kilianstollen" in Carspach. A- Soldier #1012. B- Soldiers #1018 (left) and #1019 (right) (Photo: M. Landolt). doi:10.1371/journal.pone.0109543.g001

provided by M. Landolt. No authorizations were required for the sediment sample study, which complied with all relevant regulations. Samples are stored at CNRS UMR 6249, Besancon, under the responsibility of M. Le Bailly.

Parasite extraction and microscopy

The standard RHM protocol (Rehydration-Homogenization-Microsieving) was employed to extract parasite eggs from the Carspach samples [12,13]. Five grams of each sample were rehydrated for one week in a 0.5 % trisodic phosphate (50 ml) and 5 % glycerinated water solution (50 ml). Samples were then crushed in a mortar and immersed in an ultrasonic bath (50/ 60 Hz) for one minute. The homogenized samples were filtered in microsieving columns with calibrated meshes of 315 μ m, 160 μ m, 50 μ m and 25 μ m. Intestinal parasite egg size varies between 30 and 160 μ m in length, and between 15 and 90 μ m in width [14]. In these conditions 25 μ m and 50 μ m mesh residues were kept and transferred into 4 ml tubes for analyses. Observations and measurements of parasite eggs were conducted under an optical microscopy at magnifications of x100, x400 and x600 (Olympus BX-51, Saisam software by Microvision Instrument).

Results

Samples from body #1018 and body #1019 tested positive for intestinal helminth eggs. No parasite residue was found in samples from body #1012 (table 1). Four taxa were identified during the analyses. Human roundworm eggs (*Ascaris lumbricoides*) and human whipworm eggs (*Trichuris trichiura*) were recovered, as well as one human tapeworm egg (*Taenia* sp.), and eggs from the capillariid group. Because of the sampling context, the human origin of the samples was certain, leading to a specific diagnosis for roundworm and whipworm. Average egg sizes, respectively $73.59\pm4.27 \,\mu$ m long and $50.09\pm2.59 \,\mu$ m wide for *A. lumbricoides*, and $54.48\pm2.74 \,\mu$ m long and $27.63\pm0.21 \,\mu$ m wide for *T. trichiura*, were in accordance with species descriptions (Figures 2a and 2b). As for the tapeworm, the specific diagnosis of the recovered egg was not possible using microscopy (figure 1c) due to the fact that three different species can infect humans (*T. solium*, *T. saginata* and *T. asiatica*). Moreover, because of the size of the egg ($35.18 \times 31.94 \,\mu$ m), the context of world conflict and world population mixing, all species should be considered.

Capillariid taxonomy is often debated by parasitologists and the microscopic diagnosis of the eggs remains difficult. However, it was possible to propose specific hypotheses on the basis of egg descriptions using comparative and statistical approaches. Capillariid eggs recovered in the Carspach samples were barrel-shaped, with two polar plugs, symmetric sides, and presented a double-layered shell. The inner layer was hyaline, whereas the outer layer displayed fine and relatively dense network-like ornamentation. Egg measurements were $65.56\pm1.69~\mu m$ long (including plugs) and $28.64\pm0.46~\mu m$ wide (n = 6) (Figure 3).

Among the Capillariids that can infect humans, the most prevalent are Calodium hepaticum (syn. Capillaria hepatica), Eucoleus aerophilus (syn. Capillaria aerophila) and Paracapillaria philippinensis (syn. Capillaria philippinensis, Aonchotheca philippinensis) [14,15]. Eggs of C. hepaticum are barrel-shaped with shallow polar prominences, and a distinct radiate striated shell. Egg measurements are 51-68 µm long and 30-35 µm wide [16,17,18,19]. E. aerophilus eggs are barrel-shaped, asymmetric and the outer shell layer presents a thick mesh with wide depressions. Egg measurements are 59-83 µm long and 26-40 µm wide [16,20,21]. P. philippinensis eggs are peanut-shaped, present typical inconspicuous polar plugs and a striated outer layer. Egg measurements are 36-45 µm long and 21 µm wide [22,23,24]. The comparison of the egg characteristics (shape, size and ornamentation) indicated that these capillariid eggs do not correspond to those recovered in our samples. In addition, it is important to note that some species have never been mentioned in Europe, for example P. philippinensis [24,25].

Among other mammalian capillariid species, the eggs of Capillaria putorii (syn. Aonchotheca putorii), C. bovis (syn. Aonchotheca bovis), C. erinacei (syn. Aonchotheca erinacei), Aonchotheca legerae and Eucoleus gastricus could potentially match the eggs extracted from our samples, as they present an outer shell ornamented with a network [16,20,26,27,28,29,30]. The network patterns on the eggs of C. putorii, C. bovis and C. erinacei look different and slacker than those of the Carspach eggs. On the other hand, Eucoleus gastricus and Aonchotheca legerae

Table 1. Paleoparasitolo	ical results per sample.
--------------------------	--------------------------

Samples	Ascaris sp.	Trichuris sp.	Capillaria sp.	Taenia sp.
1012	-	-	-	-
1018	180	-	5	1
1019	-	2	1	-
Total	180	2	6	1

Values represent the number of egg after the analysis of ten slides. doi:10.1371/journal.pone.0109543.t001

PLOS ONE | www.plosone.org

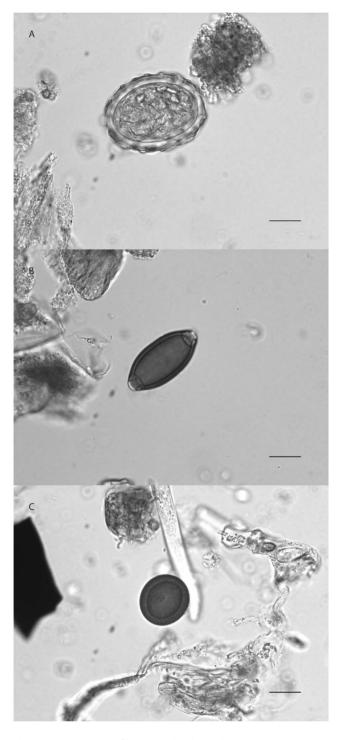

Figure 2. A. Egg of Ascaris lumbricoides (66.57×53.04 µm) recovered in individual # 1018 in Carspach "Kilianstollen". B. Egg of Trichuris trichiura (53.19×27.45 µm) recovered in individual # 1019 in Carspach "Kilianstollen". C- Egg of Taenia sp. (34.95×32.25 µm) recovered in individual # 1018 in Carspach "Kilianstollen". Scale bar = 20 µm (Photos: M. Le Bailly). doi:10.1371/journal.pone.0109543.g002

eggs, two nematodes parasitizing rodents, seem to be good possible matches.

A data set was created using all the egg criteria, which have been defined by multiple microscopic observations, and then

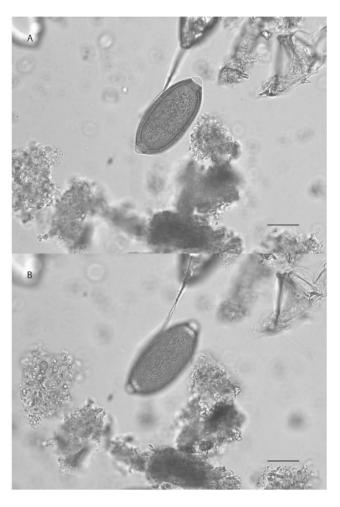

Figure 3. A. Egg of capillariid (65.03 × 28.38 µm) recovered in individual # 1018 in Carspach "Kilianstollen". B. Details on the eggshell ornamentation showing a dense and relatively thin network. Scale bar = 20 µm (Photos: M. Le Bailly). doi:10.1371/journal.pone.0109543.g003

completed with books or articles showing egg photography, as well as the egg descriptions available in the literature.

In order to improve the capillariid egg diagnosis, the Gower distance and then Ward's minimum variance clustering were applied to this data matrix. The latter included the morphological and morphometric criteria of eight mammalian capillariid eggs, all presenting a network-like outer shell (Table S1). The Gower coefficient was computed because of the various types of variables included in the matrix, namely qualitative (density) and quantitative variables (length, width). As visible on the h-clust dendrogram, the statistics confirmed that the Carspach eggs could be related to *Eucoleus gastricus*, a nematode parasitizing rodents (Figure 4).

Discussion

The presence of roundworm, whipworm and tapeworm associated with humans is not new and has been identified in archaeological samples since prehistory [31,32,33,34]. Moreover, in a recent study, *Ascaris* sp., *Trichuris* sp. and *Taenia* sp. eggs were recovered from German soldiers in the site of Entzheim (Alsace region, France), also dated to the First World War [35]. Their presence was probably the result of many parameters, such

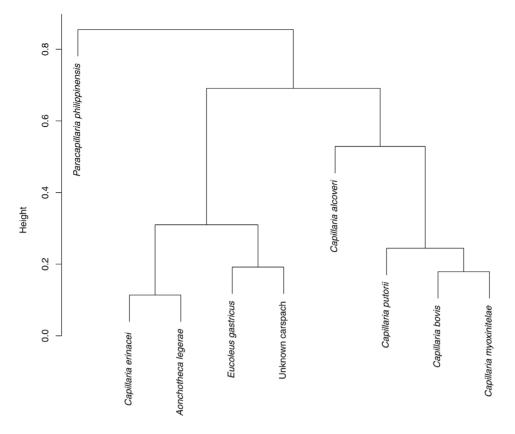

Figure 4. Hierarchical clustering established for capillariid reticulated eggs by using the Gower distance and the Ward minimum variance.

doi:10.1371/journal.pone.0109543.g004

as bad hygiene, insalubrity, close human proximity, the poor management of organic remains, undercooked or rawfood consumption and a lack of knowledge of parasites.

The presence of capillariids in humans is much more uncommon. Capillariid eggs were recorded in South American archaeological sites in Patagonia [36,37]. In Western Europe, very few mentions of capillariids are available. The first record comes from the Neolithic sites of Chalain in France, where eggs were identified, associated with probable human coprolites [38,39,40]. The authors assumed that the eggs could be transmitted by wild mammals like mustelidae. The second record comes from the Neolithic cemetery of Karsdorf in Germany where a human skeleton was analyzed for intestinal parasites. Capillariid eggs presenting a network-like sculpture on the surface were identified and the authors presumed that this was due to pollution by rodent feces [41]. Finally, in the medieval sites of Namur and Raversijde, Belgium, capillariid eggs were recovered in latrines, associated with human parasites [42,43].

In our study, the presence of capillariid eggs in human intestines also raises the question of the origin of these eggs, and the authenticity of the infection. One of the most probable hypotheses would be a case of spurious infection in which the soldiers would have accidentally ingested capillariid eggs with food, water or simply because of poor personal hygiene in the trenches. Rodents, in particular rats, which are commensal to humans, were abundant, as mentioned in soldiers' correspondence [44,45,46], and their feces could have caused widespread environmental pollution. Another way of contamination in the event of a spurious infection would be the direct consumption of rat meat, as attested by correspondence during the wars [47,48]. However, the hypothesis of an actual human infection remains plausible, and would have induced a case of horizontal host transfer that cannot be proven for the time being. It is important to note that rats, *Rattus norvegicus*, were identified during the archaeozoological study in the site.

In the case of the "Kilianstollen", the lower ranking soldier, #1018, yielded a high positivity for helminth eggs, in particular for ascariasis. The higher grades, the sergeant, #1019, and the corporal, #1012, tested slightly positive or negative. Easier access to commodities, water, and possibly a better sanitary education could explain this result.

Conclusions

For the second time in paleoparasitology, samples dated to the 20th century were studied for intestinal helminths, thereby confirming the presence of worm diseases in German soldiers during the First World conflict. Although these pathogens are ancient in Western Europe, diet and insalubrity could be the cause of or could have contributed to maintaining ascariasis, trichuriasis or tapeworm disease in soldiers, whereas the presence of infected animals, in particular rodents, surrounding humans could probably explain the case of capillariasis, as already observed during the Neolithic period [36,38]. It remains to be established whether humans were truly infected or simply acted as a transitory host. In this study, the multiple sources of contamination may reflect the poor living conditions of the combatants and the lack of knowledge of parasitic diseases at the beginning of the last century. Studying parasites in such a modern context reminds us how

parasitology knowledge is recent, but also how living conditions and parasite nosology have evolved over the past decades.

The identification of ancient parasites based on egg observation is difficult and sometimes impossible. In the case of capillariids, the comparative study of the eggshell ornamentation coupled with a statistical approach provided an appropriate solution to improve identification. Microscopy and micromorphology also appear to be a satisfactory temporary alternative to molecular analyses, which is not always applicable due to the lack of genomic data for some parasite groups. Spurred on by such tools, future paleoparasitological investigations should contribute to a better understanding of parasite cycles, history and evolution.

Supporting Information

Table S1 Matrix including morphological and micrometrical data of capillariid species producing eggs with

References

- Araujo A, Ferreira LF (2000) Paleoparasitology and the antiquity of human hostparasite relationships. Mem Inst Oswaldo Cruz 95: 89–93.
- Bouchet F, Guidon N, Dittmar K, Harter S, Ferreira LF, et al. (2003a) Parasite remains in archaeological sites. Mem Inst Oswaldo Cruz 98: 47–52.
- Jones AKG (1982) Human parasite remains: prospects for a quantitative approach. In: Hall AR, Kenward HK, editors. Environmental Archaeology in the urban context. London: Council for British Archaeology. pp. 66–70.
- Confalonieri UEC, Ferreira LF, Araujo AJG, Filho BR (1988) The use of statistical test for the identification of helminth eggs in coprolites. Paleopathol Newsl 62: 7–8.
- Fugassa MH, Araujo A, Guichon RA (2006a) Quantitative paleoparasitology applied to archaeological sediments. Mem Inst Oswaldo Cruz 101: 29–33.
- Fugassa MH, Denegri GM, Sardella NH, Araujo A, Guichon RA, et al. (2006b) Paleoparasitological records in a canid coprolite from Patagonia, Argentina. J Parasitol 92: 1110–1113.
- Fugassa MH, Sardella NH, Guichon RA, Denegri GM, Araujo A (2008a) Paleoparasitological analysis applied to museum-curated sacra from Meridional Patagonian collections. J Archaeol Sc 35: 1408–1411.
- Landolt M (2012) Archéologie de la Grande Guerre. La galerie allemande du Kilianstollen à Carspach. Archéologia 499: 30–44.
- Richter J (1934) Das Reserve-Infanterie-Regiment 94 im Weltkriege 1914-1918. Nach den Kriegsakten des Regiments und nach persönlichen Aufzeichnungen. Jena: Neuenbahn. 434 p.
- Landolt M (2014) La galerie allemande du « Kilianstollen ». Une découverte exceptionnelle pour l'archéologie de la Grande Guerre à Carspach (Haut-Rhin). Archéothéma 35: 44–49.
- 11. Landolt M, Pélissier A (2013) Carspach « Kilianstollen »: une découverte exceptionnelle pour l'archéologie de la Grande Guerre. In: Schnitzler B, Landolt M, editors. A l'Est, du nouveau ! Archéologie de la Grande Guerre en Alsace et en Lorraine. Strasbourg: Musées de la Ville de Strasbourg. pp. 281–284.
- Le Bailly M (2011) Les parasites dans les lacs nord alpins au Néolithique (3900-2900 BC) et nouvelles données dans la détection des paléoantigènes de Protozoa. Sarrebrück: Editions Universitaires Europeenes. 291 p.
- Dufour B, Le Bailly M (2013) Testing new parasite egg extraction methods in paleoparasitology and an attempt at quantification. Int J Paleopathol 3: 199– 203.
- 14. Ash LR, Orihel TC (2007) Atlas of Human Parasitology,
 $5^{\rm th}$ ed. Singapore: ASCP Press. 540 p.
- Roberts LS, Janovy J Jr (2009) Gerald D. Schmidt & Larry S. Roberts' Foundations of parasitology, 8th edition. New-York: McGraw-Hill editions. 701 p.
- Bowman DD, Hendrix CM, Lindsay DS, Barr SC (2002) Feline clinical parasitology. Ames: Iowa State University Press. 475 p.
- Carvalho-Costa FA, Silva AG, de Souza AH, Moreira CJ, de Souza DL, et al. (2009) Pseudoparasitism by *Calodium hepaticum* (syn. *Capillaria hepatica*; *Hepaticola hepatica*) in the Negro River, Brazilian Amazon. Trans R Soc Trop Med Hyg 103: 1071–1073.
- Redrobe SP, Patterson-Kane JC (2005) Calodium hepaticum (syn. Capillaria hepatica) in captive rodents in a zoological garden. J Comp Path 133 73–76.
- Resendes AR, Amaral AF, Rodrigues A, Almeria S (2009) Prevalence of Calodium hepaticum (Syn. Capillaria hepatica) in house mice (Mus musculus) in the Azores archipelago. Vet Parasitol 160: 340–343.
- Butterworth EW, Beverley-Burton M (1980) The taxonomy of *Capillaria* spp. (Nematoda: Trichuroidea) in carnivorous mammals from Ontario, Canada. Syst Parasitol 1: 211–236.
- Magi M, Guardone L, Prati MC, Torracca B, Macchioni F (2012) First report of Eucoleus boehmi (syn. Capillari boehmi) in dogs in North-Western Italy, with scanning electron microscopy of the eggs. Parasite 19: 433–435.
- 22. Cross JH (1992) Intestinal Capillariasis. Clin Microbiol Rev 5: 120-129.

network-like shell ornamentation. Density: low = low or flack; mid = middle; den = high or dense.

(XLSX)

Acknowledgments

The authors thank J-L Justine, F. Moravec, and D. Spratt for their expertise and advice.

Author Contributions

Performed the experiments: MLB. Analyzed the data: MLB LM BD. Wrote the paper: MLB ML LM BD. Excavated and provided the material for study: ML. Reviewed the bibliography: MLB BD.

- Moravec F (2001) Redescription and systematic status of Capillaria philippinensis, an intestinal parasite of human beings. J Parasitol 87: 161–164.
- Sukontason KL, Sukontason K, Piangjai S, Vogtsberger RC (2006) Ultrastructure of eggs of *Paracapillaria (Crossicapillaria) philippinensis* and evidence related to its life cycle. Micron 37: 87–90.
- Ahmed L, El-Dib NA, El-Boraey Y, Ibrahim M (1999) Capillaria philippinensis: an emerging parasite causing severe diarrhea in Egypt. J Egypt Soc Parasitol 29: 483–493.
- Justine J-L, Ferté H, Bain O (1987) Trois Capillaria (Nematoda) de l'intestin du lérot en France. Rapport avec un Capillaria de l'estomac du sanglier. Bull Mus Natn Hist Nat Paris 9: 579–604.
- Justine J-L, Ferté H (1988) Redescription de *Capillaria bovis* (Schnyder, 1906) (Nematoda, Capillarinae). Bull Mus Nath Hist Nat Paris 10: 693–709.
- Kamiya H, Ishigaki K (1972) Helminths of Mustelidae in Hokkaido. Jap J Vet Res 20: 117–128.
- 29. Pisanu B, Bain O (1999) Aonchotheca musimon n. sp. (Nematoda: Capillariinae) from the mouflon Ovis musimon in the sub-antarctic Kerguelen archipelago, with comments on the relationships with A. bilobata (Bhalerao, 1933) Moravec, 1982 and other species of the genus. Syst Parasitol 43: 17–27.
- Spratt DM (2006) Description of capillariid nematodes (Trichinelloidea: Capillaridae) parasitic in Australian marsupials and rodents. Zootaxa 1348: 1– 82.
- Bouchet F, Harter S, Le Bailly M (2003b) The state of the art of paleoparasitological research in the Old World. Mem Inst Oswaldo Cruz 98: 95–101.
- Goncalves MLC, Araujo A, Ferreira LF (2003) Human intestinal parasites in the past: New findings and a review. Mem Inst Oswaldo Cruz 98: 103–118.
- 33. Harter S (2003) Implication de la paléoparasitologie dans l'étude des populations anciennes de la vallée du Nil et du Proche-Orient: études de cas. Reims: University of Reims Champagne-Ardenne. 271 p.
- Sianto L, Chame M, Silva CSP, Goncalves MLC, Reinhard K, et al. (2009) Animal helminths in human archaeological remains: a review of zoonoses in the past. Rev Instit Med Trop Sao Paulo 51: 119–130.
- Le Bailly M, Landolt M, Bouchet F (2012) First World War German soldier intestinal worms: an original study of a trench latrine in France. J Parasitol 98: 1273–1275.
- Fugassa MH, Taglioretti V, Goncalves MLC, Araujo A, Sardella NH, et al. (2008b) *Capillaria* spp. eggs in Patagonian archaeological sites: statistical analysis of morphometric data. Mem Inst Oswaldo Cruz 103: 104–105.
- Fugassa MH, Beltrame MO, Sardella NH, Civalero MT, Aschero C (2010) Paleoparasitological results from coprolites dated at the Pleistocene-Holocene transition as source of paleoecological evidence in Patagonia. J Archaeol Sc 37: 880–884.
- Dommelier-Espejo S (2001) Contribution à l'étude paléoparasitologique des sites néolithiques en environnement lacustre dans les domaines jurassien et périalpin. Reims: University of Reims Champagne-Ardenne. 248 p.
- Bouchet F (1997) Intestinal capillariasis in neolithic inhabitants of Chalain (Jura, France). Lancet 349: 256.
- Bouchet F, Bentrad S, Dommelier S, Paicheler JC, Pétrequin P (1997) Capillariose intestinales: Nématodoses du Néolithique. Bull Soc Fr Parasitol 15: 49–54.
- Dittmar K, Teegen WR (2003) The presence of Fasciola hepatica (Liver-fluke) in humans and cattle from a 4,500 year old archaeological site in the Saale-Unstrut Valley, Germany. Mem Inst Oswaldo Cruz 98: 141–143.
- da Rocha GC, Harter-Lailheugue S, Le Bailly M, Araújo A, Ferreira LF, et al. (2006) Paleoparasitological remains revealed by seven historic contexts from "Place d'Armes", Namur, Belgium. Mem Inst Oswaldo Cruz 101 (suppl 2): 43– 52.

- Fernandes A, Ferreira LF, Gonçalves MLC, Bouchet F, Klein CH, et al. (2005) Intestinal parasite analysis in organic sediments collected from a 16th-century Belgian archeological site. Cad Saude Publica 21: 329–332.
- Jünger E (1920) In Stahlgewittern. Hannover: Aus dem Tagebuch eines Stoßtruppführers. 181 p.
 Nicot J (2003) Les Poilus ont la parole: lettres du front: 1917-1918. Bruxelles:
- Nicot J (2003) Les Poilus ont la parole: lettres du front: 1917-1918. Bruxelles: Editions Complexe. 592 p.
- 46. Remarque EM (1929) Im Westen nichts Neues. Berlin: Propyläen-Verlag. 288 p.
- Anonymous (1871) La cuisinière assiégée ou l'art de vivre en temps de siège par une femme de ménage. Paris: A. Laporte. 38 p.
- du Pre Labouchere H (1871) Diary of the besieged resident in Paris. London: Hurst and Blackett. 391 p.